

14 RESEARCH PROPOSAL

1963 - NOW

No.1 pollen extract Global brand

"Research is the key to unlocking new knowledge and advancing our understanding of the world."



STEM CELL SUPPLEMENTS

Pollitin is a high quality natural extract. extracted from rye pollen under the production and research with technology The same standard as the production of drugs according to the requirements of the World Health Organization. therefore has been registered as "NUTRACEUTICAL" or "nutritional therapeutic nutrition" receiving the ORAC standard or the antioxidant concentration and the CAP-e Test or the ability to be absorbed into red blood cells at a very high level

The body receives almost 100% of the nutrients that are extracted from rye grass pollen. Sold to more than 50 countries on 6 continents around the world for more than 50 years, Swedish researchers have found that research studies. extracted from rye pollen contains Substances that are essential for the creation of new life in the plant family and are fundamental in the food chain. It is a natural anabolic steroid.

It has been proven by scientific laboratories that Contains a variety of nutrients including vitamins, minerals, phytosterols, carotenoids, flavonoids, nucleic acids, amino acids, substances necessary for the synthesis of RNA and DNA, antioxidant activity, enzymes, saturated fatty acids, precursors in the synthesis of prostaglandins.

So extracted from rye pollen Therefore, it is the ideal food for use in helping to make the body healthy and perfect holistic. Because there are nutrients that help to relieve fatigue, have antioxidants. The main culprit that causes many serious diseases to humans, contains important substances such as phytosterols that help boost immunity. keep the body healthy until able to cope with various illnesses caused by facing pollution and germs on a daily basis more effectively

IN SCIENCE WE TRUST



CELL REPAIRING

Research has confirmed that there are more than 300 types of nutrients, vitamins, minerals that are essential for the care of the body and cells.



NUTRASCEUTICAL

Contains important substances that have antioxidant properties. Thus helping to slow down aging and help your skin look better.



BODY IMMUNE DEFENCE

Research reports on efficacy that helps to inhibit prostatitis caused by hormones



PHARMACEUTICAL FOOD

Contains nucleic acids and other important substances that stimulates the body to create interferon to stimulate white blood cells to work more efficiently better deal with germs

GUARANTEED WORLD-CLASS PRODUCTION STANDARDS



POLLITIN - EXCLUSIVE STEM CELL SUPPLEMENTS

Our premium natural extracts originate from meticulously selected flower pollen found in "Rye." These extracts undergo a unique proprietary production process crafted by Graminex L.L.C. in Ohio, United States. This exclusive process encompasses every stage, from cultivation and harvesting to the creation of high-quality natural extracts, specifically G60 and G63, derived from GBX flower pollen particles. Graminex holds the sole rights to this process and maintains adherence to strict pharmaceutical production standards in alignment with the World Health Organization's requirements.

Our extracts are renowned for their world-class production standards, boasting ORAC certification for exceptionally high antioxidant concentration and CAP-e Test accreditation, which signifies outstanding absorption into red blood cells. Over more than five decades, we have consistently refined and improved our product's efficacy.

Registered as a "NUTRACEUTICAL" or "nutritional therapy," Pollitin addresses issues at the cellular level, offering antibacterial properties and reinforcing immunity. By delivering essential nutrients tailored to various bodily systems, it equips the body to effectively combat abnormal cells. Our dedication to research is exemplified by over 150 certifications from medical and pharmaceutical institutions.

Moreover, Pollitin is not only a national achievement but a global triumph, available in over 50 countries. Our exclusive patented production process sets us apart as the sole producer of this unique formulation globally, rendering it impossible for anyone else to replicate our success in extracting and utilizing these flower pollen particles.

Pollitin - สารอาหารบำบัดเซลล์

สารสกัดธรรมชาติคุณภาพสูง สกัดจากเกสรดอกไม้ จาก "ข้าวไรย์" ที่มีสูตรลับเฉพาะของ บริษัท (Graminex L.L.C.) ที่รัฐโอไฮโอ ประเทศสหรัฐอเมริกา ในการปลูก เก็บ และผลิตสกัดธรรมชาติคุณภาพสูง G60, G63 จากอณูละอองเกสรดอกไม้ GBX, Graminex® เอกสิทธิ์เฉพาะของบริษัท Graminex เท่านั้นที่ผลิตได้เพียงเจ้าเดียวในโลก ภายใต้การควบคุมมาตรฐานการผลิตตามข้อกำหนดขององค์การอนามัยโลก

จนเราได้รับการรับรองมาตรฐานการผลิตระดับโลก ระดับเดียวกับการผลิตยาเพราะ Pollitin ได้รับการทดสอบค่า ORAC หรือ ค่าระดับความเข้มข้นของสารต้านอนุมูลอิสระที่สูงมาก และ CAP-e Test หรือ ค่าความสามารถในการดูดซึมเข้าสู่เม็ดเลือดแดงในระดับที่สูงจนได้รับ

การขึ้นทะเบียนเป็น "NUTRACEUTICAL" หรือ "โภชนเภสัช สารอาหารบำบัดระดับเซลล์" ที่สามารถแก้ไขปัญห่าฟื้นฟูได้ลึกถึงระดับเซลล์ มีฤทธิ์ฆ่าเชื้อแบคทีเรีย และมีผลเสริมสร้างภูมิคุ้มกันต้านทานเมื่อเซลล์ต่างๆ ได้รับสารอาหารที่เหมาะสมตามระบบต่างๆ ในร่างกาย ส่งผลให้ร่างกายสามารถต่อสู้กับ เซลล์ที่ผิดปกติภายในร่างกายได้ถึง 95% และยังคงได้รับการรับรองมาตรฐานการผลิตและประสิทธิภาพจากองค์กรต่างๆ มากมายระดับโลก รวมไปถึงยังได้รับรางวัลการันตีอีกมากมายจาก เอกสิทธิ์สูตรลับพิเศษเฉพาะของ Graminex ทำให้สินค้ามีคุณภาพและเกิดผลลัพธ์ที่ดีและน่าเชื่อถือ จนได้รับการยอมรับระดับสากลอีกด้วย

ตลอดระยะเวลากว่า 50 ปี เราได้มีการวิจัยพัฒนาประสิทธิภาพอย่างต่อเนื่อง มีการวิจัยจากสถาบันทางการแพทย์และเภสัชกรรมรับรองมากกว่า 150 การวิจัย เรามีความภูมิใจอย่างมากในการเป็นผู้ผลิตหนึ่งเดียวของโลกที่ได้ครอบครอง ถ้อยสิทธิ์ เอกสิทธิ์กระบวนการผลิตและสูตรเฉพาะ G60 และ G63 จากละอองเกสรดอกไม้ชนิด GBX ที่ไม่มีใครสามารถทำได้ ส่งผลให้ Pollitin เป็นที่ยอมรับจากคนจำนวนมากใน 6 ทวีป 50 ประเทศทั่วโลก และได้รับผลตอบแทนที่ดีจากผู้บริโภคในการซื้อซ้ำสินค้าอย่างต่อเนื่องมากกว่า 50 ปี

"Happy MPM: The exclusive importer and distributor of Pollitin in Thailand, Laos, Vietnam, Myanmar, and Malaysia for over two decades. our commitment to unparalleled reliability has touched the lives of over one billion consumers worldwide."



TOPPIC

Contents

- 1. สารสกัดจากเกสรดอกไม้ CERNITIN GBX VS CERNITIN T60
- 2. งานวิจัยเกี่ยวกับเกสรดอกไม้ต่อโรคมะเร็ง
- 3. งานวิจัยเรื่องโรคหัวใจ
- 4. งานวิจัยเกี่ยวกับโรคเบาหวาน
- 5. งานวิจัยเกี่ยวเรื่องพืชสุราเรื้อรัง
- 6. งานวิจัยเกี่ยวกับภาวะโรคอ้วน
- 7. งานวิจัยเกี่ยวกับโรคตับ
- 8. งานวิจัยเกี่ยวกับโรคที่เกิดจากเชื้อไวรัสต่างๆ
- 9. งานวิจัยเกี่ยวกับการสืบพันธุ์
- 10. ผลการวิจัยเกี่ยวกับความผิดปกติของหญิงวัยหมดประจำเดือน
- 11. งานวิจัยเกี่ยวกับโรคภูมิแพ้
- 12. งานวิจัยเกี่ยวกับเกสรดอกไม้และผลกระทบบอื่นๆ
- 13. งานวิจัยเกี่ยวกับเกสรดอกไม้และผลกระทบท่อภูมิคุ้มกัน
- 14. งานวิจัยเกี่ยวกับเกสรดอกไม้และผลต่อตับ
- 15. งานวิจัยเกี่ยวกับเกสรดอกไม้และผลต่อการปรับตัวของกล้ามเนื้อ
- 16. งานวิจัยเกี่ยวกับเกสรดอกไม้และ Saw Palmetto
- 17. งานวิจัยเกี่ยวกับเกสรดอกไม้และผลกระทบท่อมลูกหมาก
- 18. งานวิจัยเกี่ยวกับกระเพาะปัสสาวะ
- 19. งานวิจัยเกี่ยวกับการต้านอนุมูลอิสระ
- 20. งานวิจัยเกี่ยวกับกล้ามเนื้อและข้อต่อ
- 21. การวิจัยเกี่ยวกับหลอดเลือดและไขมัน



14

งานวิจัย
เกสรดอกไม้และ
ผลกระทบต่อตับ



Flower Pollen Extract and its Effect on the Liver

The Effect of Pollen on the Changes in the Liver of Laboratory Rats Evoked by Ethionine, Carbon Tetrachloride, Allyl Alcohol and Galactosamine

Samochowicz L, Wojcicki J

Doses of 50 mg/kg body weight and 200 mg/kg of Cernitin™ T 60 and Cernitin™ GBX may be used over 14 days for effective protection of rat liver cells from toxic action of ethionine. Application of CCl₄ caused damage to the liver of rats. Such damage may be mitigated by both Cernitin™ preparations, particularly by Cernitin™ T 60. The damage was further reduced by Cernitin, following administration of allyl alcohol, with increase in transaminase, phosphatase, and bilirubin activities being used as criteria for measurement. The liver-protecting effect of Cernitin™ was confirmed in histopathological investigations. Cernitin™ prevented much of the damage actually caused by galactosamine.

PMID: 2619446, UI: 90146775

Arch Exp Veterinarmed 1989;43(4):521-32



Flower Pollen Extract and its Effect on the Liver

The Effect of the Pollen Extracts Quercitin and Cernitin on the Liver Lungs and Stomach of Rats Intoxicated with Ammonium Fluoride

HUMICZEWSKA M., HERMACH U., PUT A. 1994. The effect of the pollen extracts Quercitin and Cernitin on the liver, lungs, and stomach of rats intoxication with ammonium fluoride. *Folia biol. (Krakow)* 42: 157-166.

Quercitin and Cernitin are not in themselves toxic to rats. When administered at the time of intoxication of the animals with ammonium fluoride, they reduced the noxious effects of the toxic agent in the liver and lungs. It is suggested that Quercitin and Cernitin might play a protective role during prolonged exposure to ammonium fluoride. Neither ammonium fluoride nor Quercitin or Cernitin seem to exert any effect on the stomach.

Key words: pollen extracts, Quercitin, Cernitin, liver, lungs, stomach, ammonium fluoride.

Mirosława HUMICZEWSKA, Urszula HERMACH, Department of Biology, Pomeranian Medical Academy, Powstancow Wielkopolskich 72, 70-111 Szczecin, Poland. Anna PUT, Department of Pharmacology and Toxicology, Pomeranian Medical Academy, Powstancow Wielkopolskich 72, 70-111 Szczecin, Poland.

Fluoride compounds are one of the most potent ecotoxins (MARIER 1972; GROTH 1975; MARKIEWICZ 1981). Several publications discuss the toxic action of fluorine and the problem of reducing its emission (GUMIŃSKA 1981; MARKIEWICZ 1981; DOMINICZAK *et al.* 1982; HUMICZEWSKA *et al.* 1989). In the search for cheap, easily available pharmacological means, devoid of side effects, which would reduce the harmful changes occurring with prolonged intoxication with fluorides, attention was paid to pollen extracts. The latter, which have been employed for years in phytotherapy (c.f. OZAROWSKI 1982), were found to be very useful in various diseases of the kidneys and liver, playing a role also in detoxication processes (SCHWARTZ *et al.* 1982; KULAWIAK 1986). New, previously not described, characteristics of pollen were revealed in investigations carried out in the Department of Pharmacology and Toxicology of the Pomeranian Medical Academy in Szczecin (KULAWIAK 1986; CEGLECKA 1991, 1991a; MYŚLIWIEC 1992). However, those studies do not cover all the possibilities of exploiting pollen extracts. Further investigations are therefore needed to establish their pharmacological characteristics and, possibly, other appliances.

The aim of the present study was to investigate the histological and histochemical changes occurring in the lungs, liver, and stomach of rats exposed to ammonium fluoride (NH₄F), and to assess the possible beneficial effect on such

changes of two pollen extracts, Quercitin and Cernitin, known as detoxicating agents.

Materials and Methods

Animals

The investigations were carried out on 160 inbred, male Wistar rats, weighing approximately 300g each. Throughout the experiment the animals were fed a standard granulated chow and received water *ad libitum*.

Exposition to ammonium fluoride (NH₄F)

The animals were placed in a toxicological chamber in which the parameters of humidity and temperature were adapted each time to those prevailing in the animal room. The air flow through the chamber was 10 m³/h. Ammonium fluoride was introduced as aerosol at a concentration of 2 mg/m³ of air, and controlled constantly by means of an ionoselective fluoride electrode. The above concentration corresponds to the so-called Highest Permissible Concentration established for men exposed to fluoride compounds at 0,0016 mg/m³ of air (Decree of the Polish Council of Ministers, September 30, 1980).

In the present investigation the animals were exposed to ammonium fluoride for 6 h daily, 5 days a week.

Pollen extracts

As pollen extracts Quercitin and Cernitin were applied. Quercitin (synthesized in the Department of Inorganic Chemistry of the Rzeszów Branch of the Kraków Technical University) is a mixture of natrium salts of quercitin 8.5 disulphonic acid i.e. of Na₂QDSA in which NaQSA-5' and NaQSA-8 appear at the ratio 1:1 (unpublished data).

Cernitin (AB Cernelle, Vegeholm, Sweden) appears in two forms, as a fraction soluble in water (Cernitin T 60), and as a fraction soluble in lipids (Cernitin GBX). Cernitin T 60 contains from 60 to 92% of aminoacids, and Cernitin GBX from 10 to 16% of phytosterols (NIELSON *et al.* 1987, SEPPÄNEN 1989). In medicine mixtures of the two fractions are used (NIELSON *et al.* 1987).

On days when the rats were exposed to ammonium fluoride the appropriate groups also received Quercitin and Cernitin preparations, previously added to their chow. The doses applied are given below.

Grouping of animals

The animals were divided into two series, each comprising 8 groups of 10 rats.

Those of series I (Groups 2-8) were exposed to ammonium fluoride and/or given pollen-extracts for 3 months, while those of Series II (Groups 10-16) underwent the same experimental procedure but for 6 months.

Group 1 was the control for Series I, and Group 9 for Series II. The two control groups were neither exposed to NH₄F, nor given pollen extracts and remained throughout the experiment in the animal room.

Groups 2 and 10 received Quercitin at dose I, i.e. 32mg/kg b.w./day.

Groups 3 and 11 received Quercitin at dose II, i.e. 20mg/kg b.w./day.

Groups 4 and 12 received Cernitin T 60 (100 mg/kg b.w./day and simultaneously, Cernitin GBX (200mg/kg b.w./day).

Groups 5 and 13 were exposed to NH₄F only.

Groups 6 and 14 were exposed to NH₄F and received Quercitin at dose I (as the animals of Groups 2 and 10, respectively).

Groups 7 and 15 were exposed to NH₄F and received Quercitin at dose II (as the animals of Groups 3 and 11, respectively).

Groups 8 and 16 were exposed to NH₄F and received Cernitin (as the animals of Groups 4 and 12, respectively).

After conclusion of the experiments (Series I, i.e. Groups 2-8, and Control Group 1 after 3 months), and Series II, i.e. Groups 10-16, and control Group 9 after 6 months the animals were killed by decapitation.

Histology and histochemistry

After killing the animals, the lungs, liver, and stomach were dissected out. Tissue specimens intended for histological examination were fixed in Bouin's fluid, embedded in paraffin, sectioned at 8mm, and stained with Mayer's heamatoxylin and aqueous eosin.

For histochemical analysis the tissues were immediately frozen, and alter cut on a cryostat into 10µm sections. Histochemical reactions performed on this (unfixed) material included (1) succinic dehydrogenase (SDH) using sodium succinate as substrate, according to Nichlas (PEARSE 1968), (2) acid phosphatase (AcP), and (3) alkaline phosphatase (AIP), using sodium-glicerophosphate as substrate according to Gomori, (PEARSE 1972). Following incubation at 37° C (SDH for 30min AcP and AIP for 60min), the sections were embedded in glycerogel. In order to confirm the specificity of the particular enzymatic reactions, control reactions without the substrates were simultaneously run.

Results

Histological observations

Hematoxylin and eosin (HE) stained sections of the liver, lung, and stomach of control animals (Groups 1 & 9) showed that the morphological picture of all the investigations organs was normal (Figs 1 & 5).

L i v e r. In the liver of experimental animals exposed to ammonium fluoride for 3 months (Group 5) the liver cells appeared brighter, this being caused by excessive accumulation of glycogen. The blood vessels were extended, and in places fibrosis could be seen (Fig. 2).

After 6 months exposure to NH_4F (Group 13), apart from the changes described above, the laminar structure of lobules was obliterated, particularly at their peripheral parts. Liver cells seemed to be diffused, and no clear borders between them were seen. The connective tissue strands were more extensive (Fig. 3).

In the animals of groups 2, 3, and 4, which for 3 months received pollen-extracts only, no differences in comparison with control Groups 1 and 9 were detected. Similarly, no changes were

found in the liver of animals given only pollen extracts for 6 months (Groups 10, 11 & 12).

Rats exposed for 3 months to ammonium fluoride, but receiving simultaneously Quercitin at dose I or II (Groups 6 & 7), of Cernitin (Group 8) also did not reveal any differences, compared with controls.

The same was true for animals of Groups 15 and 16 (intoxicated for 6 months, but simultaneously given Quercitin at dose II or Cernitin). However, in the rats of Group 14 (exposed to NH_4F for 6 months, and given Quercitin at dose I), some parts of the liver showed obliteration of the laminar structure as well as extension of the interlobular blood vessels (Fig. 4).

L u n g s. The results of histological observations of the lungs are summarized in Table 1.

No pathomorphological changes were visible either in control Groups 1 and 9, or in rats which received pollen extracts only (i.e. Groups 2, 3, 4, 10, 11 & 12).

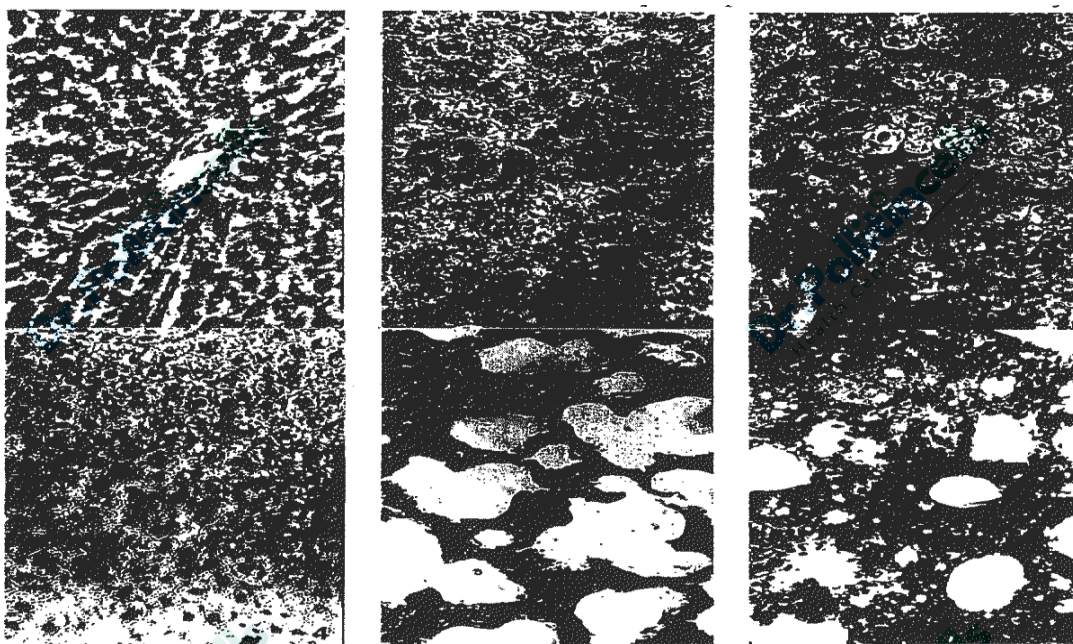

Fig. 1. Liver of a control rat (Group 9); identical pictures were observed in control Group 1. HE \times 140. Fig. 2. Liver of a rat exposed for 3 months to ammonium fluoride (Group 5). Note the brightening of liver cells, the extension of blood vessels, and signs of fibrosis HE \times 150. Fig. 3. Liver of a rat exposed for 6 months to ammonium fluoride (Group 13). Note the extension of connective tissue strands HE \times 150. Fig. 4. Liver of a rat exposed for 6 months to ammonium fluoride, but simultaneously receiving Quercitin at dose I (5 mg/kg/day), (Group 14). Note some extension of capillaries, and, in at places, obliteration of the laminar structure HE \times 150. Fig. 5. Lung of control rat (Group 9); identical pictures were observed in control Group 1. HE \times 150. Fig. 6. Lung of a rat exposed for 6 months to ammonium fluoride (Group 13). Note numerous extravasations of erythrocytes HE \times 150.

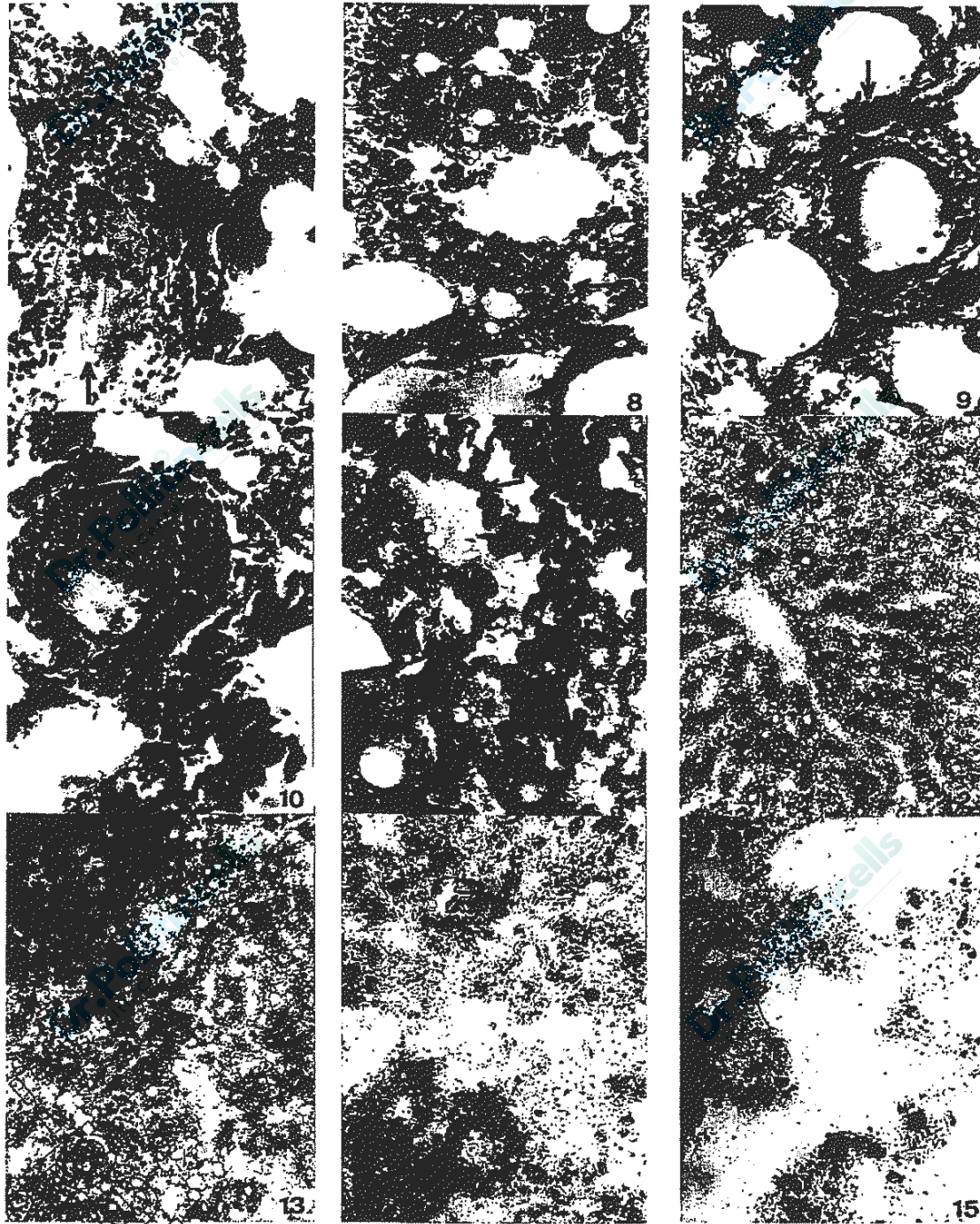

Fig. 7. Lung of a rat exposed for 6 months to ammonium fluoride (Group 13). Note general oedema and, in the alveoli, effusional fluid, erythrocytes, macrophages and desquamated respiratory epithelial cells HE \times 150. Fig. 8. Lung of a rat exposed for 6 months to ammonium fluoride (Group 13). Note concretions of haemosiderin in the macrophages HE \times 150. Fig. 9. Lung of a rat exposed for 6 months to ammonium fluoride (Group 13). Note numerous accumulations of acidophilic leucocytes HE \times 150. Fig. 10. Lung of a rat exposed for 6 months to ammonium fluoride (Group 13). Note numerous accumulations of lymphoidal cells HE \times 150. Fig. 11. Lung of a rat exposed for 3 months to ammonium fluoride (Group 5). Note the extension of alveoli filled with effusional fluid HE \times 150. Fig. 12. Liver of a control rat (Group 1). The activity of succinic dehydrogenase is moderate \times 150. Fig. 13. Liver of a rat exposed for 6 months to ammonium fluoride (Group 13). The activity of succinic dehydrogenase is weak \times 150. Fig. 14. Lung of a control rat (Group 9). The activity of succinic dehydrogenase is moderate \times 150. Fig. 15. Lung of a rat exposed for 3 months to ammonium fluoride (Group 5). The activity of succinic dehydrogenase is weak \times 150.

Table 1

Morphological changes in the lungs of rats exposed to ammonium fluoride (NH₄F) and/or to the pollen extracts Quercitin (Qu. I, dose 5 mg/kg. b.w./ day; Qu. II, dose 20 mg/kg b.w./day) or Cernitin (C., dose 200 mg/kg b.w./day) during 3 and 6 months

	Groups	Treatment	Extravasations of erythrocytes	Oedemateous changes	Hypertrophy of lymphatics	Acidophilic leucocytes
SERIES I (3 months)	1	Control				
	2	Qu. I				
	3	Qu. II				
	4	C.				
	5	NH ₄ F	numerous	moderate		numerous
	6	NH ₄ F+Qu. I	single	weak		single
	7	NH ₄ F+Qu. II	single	weak		
	8	NH ₄ F+ C.	single	weak		
SERIES II (6 months)	9	Control				
	10	Qu. I				
	11	Qu. II			moderate	
	12	C.				
	13	NH ₄ F	very numerous	intense	strong	very numerous
	14	NH ₄ F+Qu. I	numerous		moderate	numerous
	15	NH ₄ F+Qu. II	numerous	moderate	moderate	numerous
	16	NH ₄ F+ C.	numerous	moderate	moderate	numerous

In the remaining experimental groups, which were all exposed to ammonium fluoride, more or less frequent or pronounced extravasations of erythrocytes, lymphoedema, and hypertrophy of the lymphatics could be observed. These symptoms were strongest in animals intoxicated only with ammonium fluoride for 6 months (Group 13), in which in the alveoli not only effusional fluid but also desquamated respiratory epithelium cells (Fig. 7), erythrocytes, and macrophages were visible. The latter could be seen also in the interalveolar septa, and within the respiratory epithelium (Fig. 6). In the macrophages numerous large concretions of haemosiderin (Fig. 8), originating as the result of phagocytosis of erythrocytes, could be seen. In Group 13 also very distinct hypertrophy of the lymphatics was visible. This was particularly evident around the blood vessels and bronchioli, where often infiltrations of lymphoidal cells (Fig. 10), accompanied by pneumocytes and numerous acidophilic leucocytes (Fig. 9) were observed.

Similar changes, but less intense, were found in Groups 14, 15 & 16 (NH₄F intoxication for 6 months, and simultaneous application of Quercitin or Cernitin), and in Group 5 (rats exposed only to NH₄F for 3 months), (Fig. 11).

In Groups 6, 7 & 8 (intoxication for 3 months plus simultaneous application of Quercitin or Cernitin), the morphological picture of the lungs did not essentially differ from that in controls, the only difference being the accumulation of small quantities of effusion in some of the alveoli.

S t o m a c h. In the stomach only the morphological characteristics of the mucous membrane were analyzed. Neither in the surface and glandular epithelium, nor in the lamina propria and muscularis mucosae could any differences between experimental and control animals be observed.

Histochemical observations

The results of histochemical observations are summarized in Table 2.

Succinic dehydrogenase (SDH)

L i v e r. In control animals (Groups 1 & 9) succinic dehydrogenase appeared as a microgranular reaction, which was usually strongest around the central vein of the lobules. General, SDH activity in both control groups could be classified as moderate (Fig. 12).

Activity of succinic dehydrogenase (SDH), acid phosphatase (AcP), and alkaline phosphatase (AIP) in the liver, lungs, and stomach of rats exposed to ammonium fluoride (NH₄F), and/or to the pollen extracts Quercitin (Qu. I, dose 5 mg/kg b.w./day; Qu. II, dose 20 mg/kg b.w./day), or Cernitin (C., dose 200 mg/kg b.w./day) during 3 and 6 months

Groups	Enzymes Treatment	SDH			AcP			AIP			
		Liver	Lungs	Stomach	Liver	Lungs	Stomach	Liver	Lungs	Stomach	
SERIES I (3 months)	1	Control	+++	+++	+++++	+++++	+	++++	+	+++	+++
	2	Qu. I	+++	+	+++++	+++++	+	++++	+	+	+++
	3	Qu. II	+++	++++	+++++	+++++	+	++++	+	+	+++
	4	C.	+++	+++	+++++	+++++	+	++++	+	+++	+++
	5	NH ₄ F	+	+	+++++	+	+++	++++	+++	+++++	+++
	6	NH ₄ F+Qu. I	+++	+++	+++++	++++	+	++++	+	+++	+++
	7	NH ₄ F+Qu. II	+++	+++	+++++	++++	++++	++++	+	+++	+++
	8	NH ₄ F+ C.	+++	+++	+++++	++++	++++	++++	+	+++	+++
SERIES II (6 months)	9	Control	+++	+++	+++++	+++++	+++	++++	+	+++	+++
	10	Qu. I	+++	+	+++++	++++	+++	++++	+	+	+++
	11	Qu. II	+++	++++	+++++	++++	+	++++	+	+	+++
	12	C.	+++	++++	+++++	++++	+	++++	+	+++	+++
	13	NH ₄ F	+	+	+++++	+	++++	++++	+++	++++	+++
	14	NH ₄ F+Qu. I	+++	+++	+++++	+++	++++	++++	+	+++	+++
	15	NH ₄ F+Qu. II	+++	+++	+++++	++++	++++	++++	+	+++	+++
	16	NH ₄ F+ C.	+++	+++	+++++	+++	++++	++++	+	+++	+++

Activity: + very weak; ++ weak; +++ moderate; ++++ strong; +++++ very.

In rats exposed only to ammonium fluoride for 3 or 6 months (Groups 5 & 13) SDH activity decreased (Fig. 13).

In the remaining groups, i.e. in both those exposed to NH₄F and receiving pollen extracts and those given pollen extracts only, the activity of SDH did not differ from that observed in the controls.

L u n g s. In untreated control rats moderate SDH activity was observed in all cells of the interalveolar septa and in the walls of bronchioles. In the ciliated epithelium of the latter and in the blood vessels it was higher and could be classified a strong (Fig. 14).

In Groups 5 and 13 (exposed to NH₄F for 3 and 6 months, respectively), and in Groups 2 and 10 (animals intoxicated with ammonium fluoride, and given Quercitin at dose I during 3 and 6 months, respectively), the reaction was less intense (Fig. 15), the only exception being alveolar phagocytes in which SDH activity was in all the mentioned groups fairly strong.

In Groups 3 and 11 (Quercitin at dose II for 3 and 6 months, respectively), and in Group 12 (Cernitin for 6 months) the activity of succinic dehydrogenase was higher than that in the controls, particularly within the endothelium, ciliated epithelium, and in the phagocytes present in the lumen of alveoli and bronchioles (Fig. 16). In all the remaining groups, the reactions for SDH were comparable to those described in animals of the untreated control groups.

S t o m a c h. In the stomach of the control animals (groups 1 & 9) very strong SDH activity was observed in the glandular epithelium, in the lamina propria it was moderate, while in the surface epithelium and muscularis mucosae it remained rather weak.

In none the experimental groups, i.e. intoxicated and/or treated with pollen extracts, did the activity of SDH differ from that found in the controls.

Acid phosphatase (AcP)

L i v e r. In both control groups (Group 1 and 9), the reaction for AcP was in all cells of the liver, including Kupffer cells (Fig. 17), fairly strong. Intoxication with NH₄F for 3 or 6 months (Groups

5 and 13) reduced AcP-activity in liver cells to weak, and in Kupffer cells (Fig. 18) to moderate. In all the other groups, exposed to NH₄F and/or treated with pollen extracts, the activity of AcP in the liver did not differ essentially from that in controls.

L u n g s. In control animals (Groups 1 & 9), and in those receiving pollen-extracts only (Groups 2, 3, 4, 10, 11 & 12) the cells of the interalveolar walls, as well as the epithelial cells of alveoli, bronchi, and bronchioli, revealed moderate AcP activity, the reaction being stronger only in the granular pneumocytes (Fig. 19). Intoxication for 6 months with NH₄F, with or without simultaneous treatment with pollen extracts (Group 13, 14, 15 & 16), brought about a distinct increase in the activity of AcP, which was particularly evident in the granular pneumocytes and in other cells of the interalveolar walls (Fig. 20).

S t o m a c h. In control Groups 1 and 9 the reaction for AcP was in the glandular epithelium strong, in the surface epithelium and the muscularis mucosae moderate, and in the lamina propria weak. Intoxication with NH₄F and/or treatment with pollen extracts did not cause in any of the experimental groups changes in the above-described situation.

Alkaline phosphatase (AIP)

L i v e r. The reaction for AIP in the liver of control animals (Group 1 & 9) was very weak (Fig. 21). In groups exposed to ammonium fluoride only (Groups 5 & 13) AIP activity increased to moderate (Fig. 22), while in all the other ones it did not differ from that in the controls.

L u n g s. AIP activity in the lungs of control Groups 1 and 9 was fairly evenly distributed in the interalveolar walls, and generally moderate, a slightly more intense reaction being observed in the endothelium of bronchioli and in alveolar pneumocytes (Fig. 23). In animals intoxicated with ammonium fluoride only (Groups 5 & 13), the activity of AIP was very strong, while in those receiving Quercitin, both at dose I and II, and not exposed to NH₄F (Groups 2, 3, 10 & 11), it was moderate (Fig. 24). In all the other groups (Groups 6, 7, 8, 14, 15 & 16) the activity of AIP was comparable to that in controls.

S t o m a c h. AIP activity was found mainly in the surface and glandular epithelium. It was similar in

all the experimental and control groups, and could be classified as moderate.

Discussion

Earlier studies (DOMINICZAK & SAMACHOWIEC 1982; HUMICZEWSKA *et al.* 1989), as well as the present one, showed that ammonium fluoride causes various pathological changes in the liver and lungs of rats. It is possible, however, that these changes are not only local responses of the investigated organs but also reflect more general reactions of the whole organism. In the case of the liver it should be borne in mind that it normally accumulates substantial amounts of toxic substances and therefore that, any damage to it may have further, far-reaching consequences.

Prolonged intoxication with ammonium fluoride brings about obliteration of the laminar structure of liver lobules, and more or less extensive fibrosis. These observations are similar to those described in rats with cirrhosis, which developed following intoxication with carbon tetrachloride (GEORGIJEV & KALCZAK 1967; KUNA 1980) sodium fluoride (DOMINICZAK *et al.* 1982), hydrogen fluoride (HUMICZEWSKA *et al.* 1989), and the herbicide Simazin (HUMICZEWSKA *et al.* 1990a).

Although, the changes described in the present investigation were slightly less severe than those described in the papers quoted above, it was interesting to note that when intoxication with ammonium fluoride was accompanied by the simultaneous application of the pollen extracts Quercitin or Cernitin, damage to the liver practically did not occur.

Also affected by fluoride are the lungs. Apart from their known role in various physiological and pathological processes, including the metabolism of many biologically active substances, they also participate in the detoxication of the organism (WATTENBERG & LEONG 1965; HEINEMANN & PISMANN 1969; DOLOFF 1971).

In the lungs of rats intoxicated with ammonium fluoride, numerous acidophilic leucocytes appear in the interstitial tissue, and an all-over increase in the number of lymphoidal cells takes place. While these reactions seem to be non-specific and reflect the activation of the general defense mechanisms of the organism, the

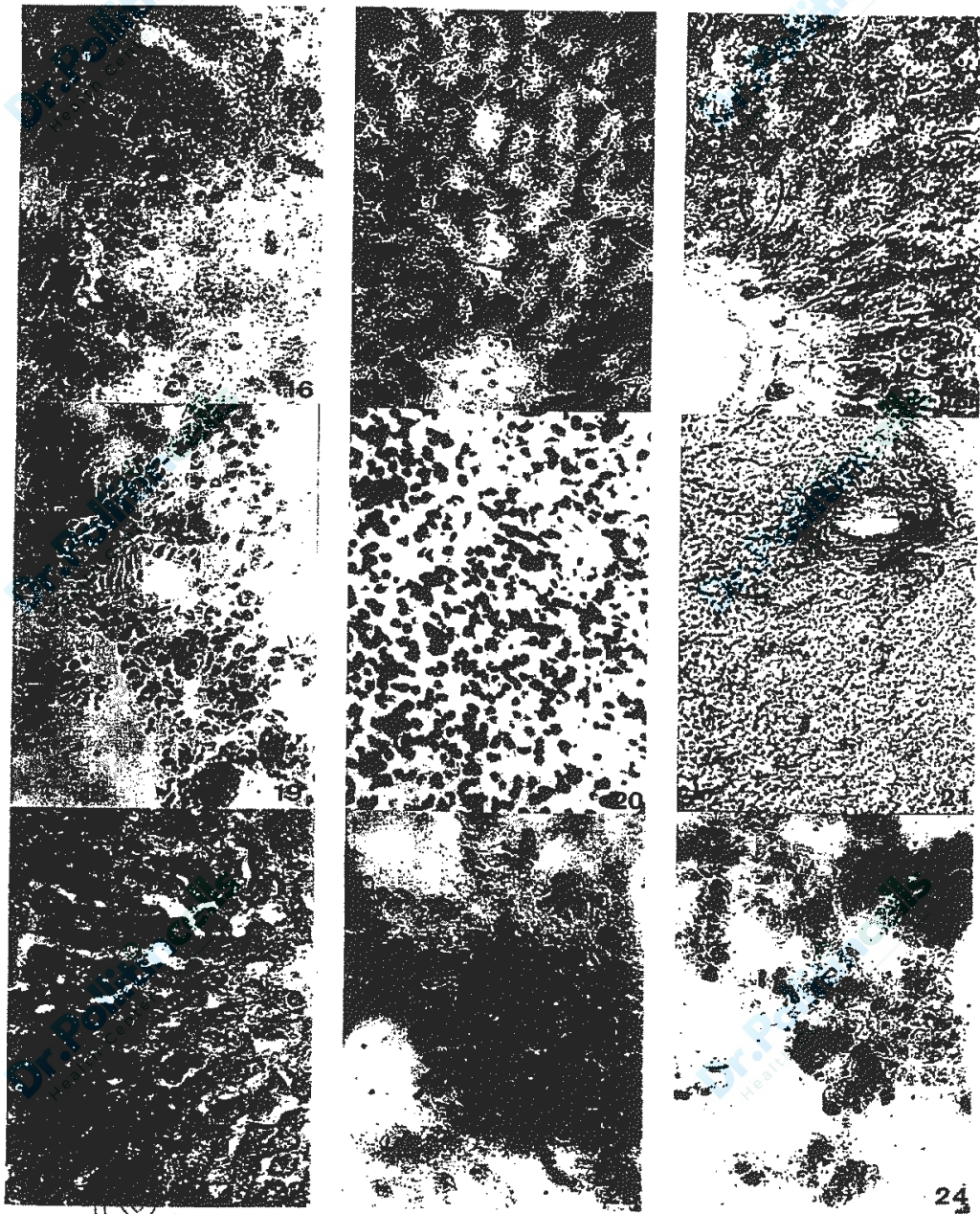

Fig. 16. Lung of a rat for 6 months receiving only Quercetin at dose II (20 mg/kg b.w./day), (Group 11). The activity of succinic dehydrogenase is strong $\times 150$. Fig. 17. Liver of a control rat (Group 9). The activity of acid phosphatase is strong $\times 150$. Fig. 18. Liver of a rat exposed for 3 months to ammonium fluoride (Group 5). The activity of acid phosphatase is weak $\times 150$. Fig. 19. Lung of a control rat (Group 1). The activity of acid phosphatase is weak $\times 150$. Fig. 20. Lung of rat exposed for 6 months to ammonium fluoride (Group 13). The activity of acid phosphatase is very strong $\times 150$. Fig. 21. Liver of a control rat (Group 9). The activity of alkaline phosphatase is very weak $\times 150$. Fig. 22. Liver of a rat exposed for 6 months to ammonium fluoride (Group 13). The activity of alkaline phosphatase is moderate $\times 150$. Fig. 23. Lung of a control rat (Group 9). The activity of alkaline phosphatase is moderate $\times 150$. Fig. 24. Lung of a rat exposed for 6 months to ammonium fluoride (Group 13). The activity of alkaline phosphatase is strong $\times 150$.

observed simultaneous increase in the number of pneumocytes and the appearance of macrophages are probably the result of defensive processes of the lung itself, aimed directly at the toxic agent.

A similar increase in the number of acidophilic leucocytes, lymphocytes, pneumocytes and macrophages was found in many other pathological states of the lungs (PARAFINIUK *et*

al. 1975; HUMICZEWSKA *et al.* 1990). Often it is also accompanied by more or less extensive extravasations of blood cells, indicating damage to the capillary walls. Injuries to the endothelium of capillaries, increasing their permeability and in consequence causing extravasations, were also described following intoxication with other substances (such as, e.g., benzene and phosphorus), during infectious diseases, and in diseases of the haemopoietic tissue (cf. DOLOFF 1971).

Blood cells extravasated into the surrounding tissues are recognized there as foreign bodies, and induce inflammatory reactions, during which they are imbibed by the accumulating phagocytes. As a result, macrophages often contain haemosiderin concretions.

The application of Quercitin or Cernitin to rats which were at the same time intoxicated with ammonium fluoride substantially reduced the pathological processes described above. The frequency of extravasations was much lower, which suggests that the pollen-extracts, which the animals received had a positive effect also on the capillaries, reducing their fragility.

The results of histochemical studies revealed that ammonium fluoride also affects the metabolic processes in the liver and lungs, but apparently not in the stomach.

The decrease in succinic dehydrogenase activity in the liver and lungs suggests that in their cells the citric acid (Krebs) cycle was blocked, which could be the result of a negative effect of F⁻ ions on these processes (MACHOY 1981, 1987).

Acid and alkaline phosphatases are similarly considered to be sensitive indicators of disturbances occurring in the course of metabolic processes. The increased activity of AIP in the liver and lungs might in this case reflect the pathological changes described in these organs following NH₄F intoxication. As suggested by SAWICKA (1980), an increase in the level of alkaline phosphatase is often connected with abnormalities in transmembrane transport.

The behavior of acid phosphatase was different, intoxication with ammonium fluoride reducing its activity in the liver, but increasing it in the lungs. On the basis of *in vitro* experiments, GALKA and

OGOŃSKI (personal communication) reached the conclusion that F⁻ ions block the activity of acid phosphatase by binding the Mg⁺² ions which are necessary for AcP activation. However, it would be difficult to explain in these terms the increase in AcP activity in the lungs, unless one assumes that either in the organism there are mechanisms which counteract the binding of Mg⁺² and F⁻ ions or that the quantities of F⁻ ions reaching the particular organs are too small to block acid phosphatase. In other histochemical and biochemical studies AcP activity was not affected or was even slightly increased following the introduction of fluoride ions (c.f. MESSER & SINGER 1976).

The investigated pollen extracts Quercitin (at dose I or dose II) and Cernitin, when applied evoked practically no negative side effects, but when given to animals simultaneously intoxicated with ammonium fluoride, they substantially reduced its negative action, or even prevented the development of negative changes. This demonstrates that Quercitin and Cernitin should be considered as protective agents in cases when prolonged exposition to fluorides is expected. Unfortunately, so far nothing is known about the mode of action of Quercitin and Cernitin, hence further investigations are needed.

References

1. CEGLECKA M. 1991a. Effect of pollen extract (Cernitin) on the course of poisoning by organic solvents (Biochemical analysis). Ph.D.Thesis. Roczniki Pomorskiej Akademii Medycznej, Szczecin **38**: 79-97. (In Polish).
2. CEGLECKA M. 1991b. Effect of pollen extract on prolonged poisoning of rats with organic solvents. *Phytother. Res.* **5**: 245-259.
3. DOLOFF C. 1971. Respirators diseases. PZWL, Warszawa. (In Polish).
4. DOMINICZAK K., SAMOCHOWIEC L., PUT A. 1982. Histological and histochemical changes in certain organs of rats as an effect of NaF, Fluoride Metabolism. PWN, Warszawa, Poznan. (In Polish).
5. GEORGUEW A., KALCZAK M. 1967 Observation of enzymes in cirrhosis of rats provoked by CC14. *Pat Pol.* **18**: 275-281. (In Polish).
6. GROTH E. 1975. An evaluation of the potential for ecological damage by chronic low level environmental pollution by fluoride. *Fluoride* **8**: 224-240.
7. HEINEMANN H. O., PISMANN A. P. 1969. Function of mammalian lung. *Physiol. Rev.* **40**: 1-3.

8. HUMICZEWSKA M., KUZNA W., PUT A. 1989. Histological and histochemical investigation on the liver, heart, lungs, and stomach of rats exposed to hydrogen fluoride. *Folia biol. (Krakow)* **37**: 181-186.
9. HUMINCZEWSKA M., KUZNA W., PUT A. 1990. Influence of ammonium fluoride NH₄F on morphology and functions of the internal organs of the rats. *Arch. Ochr. Srod.* **3-4**: 185-197. (In Polish).
10. KULAWIAK S. 1986. Pharmacological properties of the pollen flowers. Ph. D. Thesis, Pomeranian Medical Academy, Szczecin. (In Polish).
11. KUZNA W. 1980. Effect of vitamin B12 on hepatic regeneration with and without hepatectomy after previous provocation of cirrhosis with carbon tetrachloride. *Pat. Pol.* **31**: 393-404. (In Polish).
12. MACHOY Z. 1981. Effect of the fluoride compounds on the respiratory chain. *Brom. Chem. Toksykol.* **14**: 101-104.
13. MACHOY Z. 1987. Biochemical mechanism of the fluoride compounds. *Folia Med. (Crocw)* **28**: 61-63. (In Polish).
14. MARIER J. R. 1972. The ecological aspect of fluoride. *Fluoride* **2**: 92-97.
15. MARKIEWICZ J. 1981. The toxicological aspect of inorganic fluoride compounds. *Folia Med. (Cracow)* **23**: 323-327. (In Polish).
16. MESSER M., SINGER L. 1976. Fluoride- Present Knowledge in Nutrition. Megsted, Elsevier, Amsterdam.
17. MYSLIWIEC Z. 1993. Effect of pollen extracts (Cernitin preparation) on selected biochemical parameters of the liver in the course of chronic ammonium fluoride intoxication in rats. *Roczniki Pomorskiej Akademii Medycznej, Szczecin* **39**: 71-79. (In Polish).
18. NIELSON N., FROMMER J., LUNDEN R. 1987. Investigations on the chemical composition of pollen from some plants. *Acta Chem. Scand.* **11**: 101-104.
19. OZAROWSKI A. 1982. *Zioloecznictwo*. PZWL, Warszawa.
20. PARAFINIUK W., CHOSIA M., BLAZNIAK H., HUMICZEWSKA M., KRYGIER STOJALOWSKA A. 1975. Investigation on toxicology of herbicides. *Pat. Pol.* **26**: 227-245.
21. PEARSE A. G. E. 1972. *Histochemistry, Theoretical and Applied*, vol. 2, Churchill, Livingstone, Edinburgh, London.
22. SAWICKA T. 1980. Nucleolytic activity of the mammalian cells plasma membranes. *Post. Biol. Kom.* **7**: 1-18. (In Polish).
23. SEPPANEN T., LAAKSO I., WOJCICKI J., SAMOCHOWIEC L. 1989. An analytical study o fatty acids in pollen extract. *Phytother. Res.* **3**: 115-116.
24. SCHWARTZ A., SANDRA L., SUTTON W. 1982. Quercitin inhibition of the induction and function of cytotoxic lymphocytes. *Immunopharmacology* **4**: 125-137.
25. STERKOWICZ I., JOZKIEWICZ I., GUMINSKA M. 1983. Activity of selected enzymes of the blood serum in inhibitants chronically exposed to the action of fluoride compounds of industrial origin. XIX Conf. Polish Soc. Biochem. Abstracts pp. 59-60. (In Polish).
26. WATTENBER L. W., LEONG T.L. 1965. Induction of increased detoxication in the lung. *Fed. Proc.* **24**: 494-498.



Flower Pollen Extract and its Effect on the Liver

The Protective Effect of Pollen Extracts against Allyl Alcohol Damage of the Liver

By: JERZY WOJCICKI, ALEKSANDER HINEK and LEONIDAS SAMOCHOWIEC

Institute of Pharmacology and Toxicology, and Department of Histology and Embryology Medical Academy, Powstaricow Wlkp. 72, 70-111 Szczecin

In male Wistar rats the hepatoprotective effect of pollen extracts (Cernitins) against pra;ry introduced 1% allyl alcohol (0.4 ml per 100g body weight) was investigated. Cernitins were applied orally at 0.6, 24 and 30 h after allyl alcohol administration. After 48h an autopsy was performed and blood was collected for biochemical tests. Liver damage was evaluated by measurement of aminotransferases (AspAT, AIAT) and alkaline phosphatase activity, total bilirubin level in the blood serum as well as by histological examination of the livers. Cernitins significantly reduced the serum enzymes elevations induced by allyl alcohol. The hepatoprotective properties of Cernitins were confirmed by histopathological studies.

Previously we have demonstrated the protective effect of Cernitins* against carbon tetrachloride, ethionine, and galactosamine-induced damage of the liver. The aim of the present report is an examination of the effect of Cernitins on the hepatic injury evoked by allyl alcohol. It possesses the advantage of creating morphological features of damage, which may be observed in humans.

Numerous components belonging to various classes of chemical substances have been identified in pollen: essential amino acids, carbohydrates, deoxyribosides, enzymes, coenzymes, vitamins, sterols, minerals, and trace elements.

MATERIALS AND METHODS

Eighty male Wistar rats weighing 180-240 g were divided into 10 equal groups:

Group 1- controls

Group 2- received allyl alcohol (AA)

Group 3- rats were given AA and Cernitin T60 2.5 mg/kg/day,

Group 4- animals were administered AA and Cernitin T60 50 mg/kg/day,

Group 5- animals received AA and Cernitin GBX 2.5 mg/kg/day,

Group 6- rats were given AA and Cernitin GBX 50 mg/kg/day,

Group 7- was administered AA and Cernitin GBX 2.5 mg/kg/day + Cernitin T60 50 mg/kg/day,

Group 8- rats received AA and Cernitin GBX 50 mg/kg/day + Cernitin T60 50 mg/kg/day,

* Extracts from the pollens of specially selected plants: Cernitin T60 and Cernitin GBX (AB Cernelle Vegeholm, Sweden) free from antigens and other high molecular weight substances. Cernitin T60 contains water-soluble (6.0-9.2 percent of α -amino acids) while Cernitin GBX

comprises mainly fat-soluble (10-16 percent of phytosterols) substances.

Allyl alcohol prepared as 1% solution was administered as a single dose of 0.4 ml per 100 g body weight orally to rats, which were fasted for 18 h. Cernitin substances were applied orally through intubation at 0.6, 24 and 48 h after intoxication with allyl alcohol. After 48 h the autopsy of and rats was performed and blood was collected for biochemical tests: alanine aminotransferase (AIAT) and aspartate aminotransferase (AspAT) according to Reitman and Frankel, alkaline phosphatase according to the method of Bodansky and total bilirubin by the method of Malley and Evelyn. The results were analyzed by Duncan's test.

Specimens for histopathological studies were always taken from the same place of the liver,. For routine microscopic investigations they were stained with hematoxylin and eosin (HE) and for lipids presence with Sudan black.

RESULTS

Exposure of rats to a single oral dose of allyl alcohol caused a marked statistically significant increase of serum AIAT from 31.5 in the control group to 762.8. AspAT from 61.5 to 797.8 and alkaline phosphatase from 148.8 to 416.6 IU/l (Table 1). Simultaneously, total bilirubin concentration was elevated from 4.08 to 12.07 $\mu\text{mol/l}$, and liver weight was increased from 3.56 to 5.22 g per 100 body weight (Table 2)

Application of Cernitin T60 was associated with a marked drop of AIAT and AspAT activity (Table 1) as well as with a decrease of the bilirubin level and liver weight (Table 2), as compared with group 2. Effectiveness, of Cernitin T60 was found to be closely related to the dose given. The administration of Cernitin GBX was particularly effective on the serum enzymes activity as well as on the serum bilirubin concentration the higher dose gave better results. Two Cernitin fractions: T60 and GBX applied in combination caused a significant decrease of serum enzymes activity in comparison with animals receiving allyl alcohol alone.

Table 1. Serum enzymes activity (I.U/l): alanine aminotransferase (AIAT), aspartate aminotransferase (AspAT), alkaline phosphatase (AP), in rats receiving allyl alcohol (AA), and treated with Cernitin T60 and Cernitin GBX (mean \pm SE)

Table 2. Total bilirubin level ($\mu\text{mol/l}$) and liver weight (g/100g body weight) of rats receiving allyl alcohol (AA) and treated with Cernitin T60 and Cernitin GBX (mean \pm SE)

Histopathological studies showed, that the liver of rats treated with allyl alcohol developed a typical picture of the toxic effect ascribed to this alcohol. Fatty and vacuolar degeneration of hepatocytes located in the marginal zones of the lobules were demonstrated. The hepatocytes revealed the presence of 3-10 fatty droplets or were tightly fulfilled with the lipids (Fig.1). Single, completely degenerated cells were also visible. The degenerated zones of the adjacent lobules often joined each other and formed wide continued bands, which were somewhere accompanied by the focal necrosis of the whole lobules (Fig. 2). All portal spaces were infiltrated with the mononuclear leukocytes among which the single giant polycariocytes were also present. The mononuclear infiltrations often continued in the

degenerative marginal zones of the adjacent lobules. The liver of rats receiving Cernitin T60 2.5 mg per kg (group3) demonstrated the widening of the sinusoids. Many lobules looked unchanged (Fig.3), while the others showed some degenerated hepatocytes in their marginal zones.

Fig. 1. Liver of rat receiving allyl alcohol. The hepatocytes reveal the presence of fat droplets or are tightly fulfilled with the lipids. Stain: Sudan black Magn.: x 130

Fig. 2. Necrosis of the liver cells of rat treated with allyl alcohol is visible. Stain: H-E Magn.: x130

Their cells were vacuolated, but there were no fat droplets in the cytoplasm. The leukocytic infiltrations of the portal spaces were negligible and never elongated to the adjacent lobules.

In the liver of animals treated with Cernitin T60 in a dose 50mg per kg/group/4/ only widening of the sinusoids and marked activation of the Browicz-Kupffer cells were demonstrated (Fig. 4).

These cells often contained the single droplets in the cytoplasm while the hepatocytes were unchanged (Fig. %). In rats receiving Cernitin GBX 2.5 mg per kg (group %) the liver still demonstrated foci of acidophilic necrosis, but they were not so numerous as in group 2. Some hepatocytes located in the marginal zones of the lobules were highly vacuolated; however, complete cell degeneration was scarce. The liver of animals that were given Cernitin GBX 50 per kg (group 6) did not differ substantially from the control. There were no signs of hepatotoxicity except for widening of the sinusoids (Fig. 6).

Fig. 3. Liver of rat receiving allyl alcohol and Cernitin T60 2.5 mg/kg. Many lobules look unchanged. Stain: H-E. Magn.: x130

Fig. 4. Liver of rat treated with allyl alcohol and Cernitin T60 50 mg/kg. Only widening of the sinusoids and activation of Browicz-Kupffer cells can be demonstrated. Stain: H-E. Magn.: x130

Fig. 5. The picture shows the beneficial effect of Cernitin T60 50 mg/kg on allyl alcohol induced hepatic injury, No signs of necrosis are present. Stain: H-E. Magn.: x130

Fig. 6. Liver of rat receiving Cernitin GBX 50 mg/kg. There are no signs of hepatotoxicity

except for widening of the sinusoids. Stain: H-E. Magn.: x130

Fig. 7. Protective effect of Cernitin GBX 2.5 mg/kg applied in combination with Cernitin T60 50 mg/kg on the liver cell is clearly visible. Stain H-E. Magn.: x 130

Fig. 8. Liver of rat treated with Cernitin GBX 50 mg/kg and Cernitin T60 50mg/kg. No signs of necrosis are present, nevertheless vacuolar degeneration of hepatocytes can be noticed. Stain: H-E. Magn.: x 130

Protective effect of Cernitin GBX 2.5 mg per kg administered in combination with Cernitin T60 in a dose 50 mg per kg (group 7) against allyl alcohol induced hepatic alterations was evident ad well (Fig. 7). No symptoms of necrosis or fatty degeneration were observed. In some areas widening of sinusoids and activation of Browicz-Kupffer cells occurred. It seems, that the treatment of animals with a higher dose of Cernitin GBX (50 mg per kg) in combination with the same dose of Cernitin T60 (group *) did not improve the beneficial effect ascribed to the single pollen extract. Although the focal necrosis and leukocytic infiltrations were not present, nevertheless the marked vacuolar degeneration of the hepatocytes located in the marginal and intermediate zones of the lobules could be noticed (Fig. 8).

DISCUSSION

The present report illustrates, that pollen extracts can protect rat liver against acute intoxication induced by allyl alcohol. Thus, in this experiment we were able to find support for our previous investigations, especially those, which showed the beneficial effect of Cernitins on galactosamine-induced hepatic injury in rats. As already was described in the literature, silymarin also protects against galactosamine induced injury, but contrary to pollen extracts, it is ineffective against that caused by allyl alcohol. The lack of efficacy of a drug in allyl alcohol induced acute liver damage ascertains that this drug cannot be used in acute disenzymia during the development of a liver disease.

Allyl alcohol produces a periportal necrosis which either proceeds or follows the endothelial damage of the capillaries. In the first case, the early biochemical changes are characterized by alkylation of cellular macromolecules, and

inhibition of protein synthesis. According to Schon and Steidl the damage is not caused by allyl alcohol itself, but also by its split up products-acrolein and acrylo and acid appearing under the influence of nonspecific alcohol dehydrogenase of the liver. Only together with these substances it does affect intoxication and damage of the organ. The toxicity of allyl alcohol is probably also based on its double bond which binds the SH groups of corresponding enzymes and which blocks them. This principle of action would correspond to the general pathomechanism of toxic substances, which decrease the SH groups in the liver tissue, block them, and in this way finally lead to liver damage and necrosis.

Pollen extracts were applied by us three times at 0.6, 24 and 30 h after allyl alcohol had been administered. Liver function changes to various extents during 48 h due to the regenerative capacity of the liver cell. According to the above mentioned cyclicity it is proposed that liver-protecting drugs should be given cyclically too, corresponding to the changes noticed in the different enzymatic processes, i.e. at 06, 24 and 30 h after intoxication. It is to be stressed, that the pollen extracts were administered after poisoning, that means curatively. Only curative testing, using previously damaged liver, appears to be of special importance for therapy, since in human medicine, the liver protecting substances are applied to patients with a diseased liver.

Our studies do not provide adequate information concerning the mechanism by which the protective activity is brought about. Numerous chemical substances contained in pollen extracts favour the polyfactoral basis of the effect of Cernitins on the liver injury caused by allyl alcohol: supply of carbohydrates (glucose and fructose), vitamins, folic acid, and SH groups from methionine and cysteine.

The positive effect of Cernitins may be also due to the potentiated synthesis of proteins, exhibiting protective properties against the liver cell injury.

Taking into account the present study and our previous investigations on the beneficial effect of Cernitins on different types of experimental hepatic injury, as well as the synergistic effect of both Cernitins on lipid metabolism it could be concluded, that the application of Cernitin T60 and Cernitin GBX, separately or in combination, to patients suffering from liver diseases, should be considered.

REFERENCES

1. EGER W.: *Der Einfluss von Dextran and Zymosan auf die toxische Lebernekrose*. Acta Hepatol., 1956, 5/6, 1-20.
2. EGER W.: *Die Bedeutung der Sulfhydryl-, Amino- und Carboxylgruppen Kurzketziger Kohlenstoffverbindungen für die Leberschutzwirkung*. Arzneim. Forsch., 1957, 7, 601-606.
3. KRAWCZYNSKI J.: *Laboratoryjne Metody Diagnostyczne*. PZWL, Warszawa 1957.
4. KVANTA D.: *Sterols in pollen*. Acta Chem. Scand., 1968, 22, 1261-1265.
5. NIELSEN M., GROMMER J and LUNDEN B.: *Investigations on the chemical composition of pollen from some plants*. Acta Chem. Scand., 1957, 11, 101-104.
6. NIELSEN M. and HOLMSTROM E.: *On the occurrence of folic acid, folic acid conjugates and folic acid conjugases in pollen*. Acta Chem. Scand., 1957, 9, 1672-1680.
7. REITMAN S. and FRANKEL S.: *A colorimetric method for determination of serum glutamic oxalacetic and glutamic pyruvic transaminases*. Amer. J. Clin. Path., 1957, 28, 56-62.
8. ROUILLER Ch.: *The Liver*. Academic Press, New York, London 1964.
9. SAMOCHOWIEC L. and WOJCICKI J.: *Influence of Cernitin extracts on serum and liver lipids in rats fed on a high-fat diet*. Herba Polon., 1983, 29, 165-170.
10. SCHON H. and STEIDL E.: *Das Verhalten der Serumtransaminaseaktivität (Glutaminsäure- Oxalessig- saure-Transaminase) bei Allylalkoholnekrose der Rattenleber*. Klin. Wschr., 1957, 95, 354-356.
11. SCHRIEWER H. and RAUEN H. M.: *Die antihepatotische Wirkung von parenteral verabreichtem Silymarin der Galactosamin- Hepatitis der Ratte*. Arzneim.- Forsch., 1973, 23, 159-160.
12. TIMAR M.: *The biological standardisation of the liver protecting drugs*. Il Farmaco, 1974, 29, 243-250.
13. WOJCICKI J. and SAMOCHOWIEC L.: *Effect of Cernitins on the hepatotoxicity of carbon tetrachloride (CC1₄) in rats*. Herba Polon 1984, 30, 207-212.
14. WOJCICKI J., HINEK A. and SAMOCHOWIEC L.: *Inhibition of ethionine-induced rat liver injury by Cernitins*. Herba Polon. 1984, 30, 213-220.
15. WOJCICKI J., SAMOCHOWIEC L. and HINEK A.: *The effect of Cernitins on galactosamine-induced hepatic injury in rat*. Arch. Immunol. Ther. Exp. 1985, 33, 361-370.
16. WOJCICKI J. and SAMOCHOWIEC L.: *Further studies on Cernitins: screening of the hypolipidemic activity in rats*. Herba Polon. 1984, 30, 115-121.



Flower Pollen Extract and its Effect on the Liver

Effect of Cernilton on the Hepatotoxicity of Carbon Tetrachloride [CCl₄] in Rats

Jerzy Wójcicki, Leonidas Samochowiec

Laboratory of Clinical Pharmacology, Department of Pharmacology, Medical Academy, Szczecin

Cernitin correspond to microbiologically fermented pollen extracts [AB Cernelle, Vegeholm, Sweden]. Cernitin T60 contains mainly water soluble, while Cernitin GBX mainly fat soluble substances.

There are many components isolated from pollen and playing an important and fundamental role in the biological processes and cellular metabolism: essential amino acids, vitamins, enzymes, coenzymes, steroids, minerals and trace elements such as calcium, potassium, magnesium, iron, copper, zinc, manganese, titanium, molybdenum, silicon, sulfur, phosphorus, boron [1, 7, 8, 9, 10].

Composition of pollen extracts could raise the possibility, that Cernitins would be useful in preventing and management of liver injury. In this work we preliminary investigate this possibility.

Materials and Methods

Male Wistar rats weighing 170-200 g fed on a standard laboratory chow were administered CCl₄/0.25 ml per 100 g body weight/diluted with an equal volume of liquid paraffin by a stomach tube.

Cernitins were given 30 minutes prior and 4 h after CCl₄ application.

Seventy two animals were divided into six equal groups:

- group 1 – controls,
- group 2 – received CCl₄,

- group 3 – rats were given CCl₄ and Cernitin T60 50 mg/kg by a stomach tube [p.o.],
- group 4 – animals were administered CCl₄ and Cernitin T60 50 mg/kg intraperitoneally [i.p.],
- group 5 – received CCl₄ and Cernitin GBX 50 mg/kg by a stomach tube [p.o.],
- group 6 – rats were given CCl₄ and Cernitin GBX 50 mg/kg i.p

The animals were fasted for 16 h prior to autopsy. After 24 h from CCl₄ administration the blood was collected and the liver was rapidly removed, weighed and homogenized.

The following biochemical parameters were determined: serum glutamic pyruvic transaminase [SGPT] activity according to the method of Reitman and Frankel [12], serum alkaline phosphatase [SAP] activity according to the method of Bodansky [5], bilirubin level in the blood serum by the method of Malloy and Evelyn [5] and serum total protein level according to the procedure described by Gornall et al. [4]. Triglycerides concentration in the liver homogenate was estimated using Eggstein and Kreutz method [3].

Specimens for histopathological studies were always taken from the same place of the liver; for routine microscopic investigations they were stained with hematoxylin and eosin, and for the lipids presence with oil red.

The results were analyzed by Student's t-test.

Results

Treatment with CCl_4 caused a huge increase in SGPT activity and a marked increase in SAP activity [Table 1]. Intraperitoneal Cernitin T60 application was associated with a drop of SGPT activity by 52 per cent [$p < 0.01$] and SAP activity by 40 per cent [< 0.001] in rats gavaged with CCl_4 [group 4] as compared with group 2. Diminution of these enzymes activity was observed also in animals receiving Cernitin T60 orally, but this diminution was less than that noted in group 4. Nevertheless the difference was statistically significant.

Rats given CCl_4 showed a bilirubin level that was increased to 1.93 $\mu\text{mol/l}$ in comparison with the control value 0.03 $\mu\text{mol/l}$ [Table 2]. Cernitin T60 reduced bilirubin level, especially when the drug was administered intraperitoneally, from 1.93 $\mu\text{mol/l}$ [group 2] to 0.10 $\mu\text{mol/l}$ [group 4]. The reduction of the bilirubin concentration occurred in rats receiving Cernitin GBX orally, as well.

Total protein level was practically unchanged in all the examined groups [Table 3]. Treatment with CCl_4 caused the expected rise in liver triglycerides by 245 per cent [Table 4]. In animals that were administered Cernitins, there was no decrease in the liver triglycerides concentration observed.

The mean relative liver weight was significantly higher by 77 per cent in rats given CCl_4 in relation to group 1 [Table 4]. Animals of group 4 and group 5 revealed statistically significant decrease in the relative liver weight as compared with group 2.

Histopathological examination showed marked fatty infiltration [Table 5] and remarkable centrilobular necrosis in all the rats of group 2. The characteristic centrilobular changes consisted of degeneration and necrosis of parenchymal cells around central veins, while peripheral part of the lobules contained a lot of cells revealing balloon degeneration.

In animals receiving Cernitin T60 intraperitoneally [group 4] fatty infiltration of the liver cells to some degree diminished [Table 5], and necrotic changes were less severe in 6 of

10 rats. In 4 of the 6 mentioned rats necrosis of the liver parenchymal cells was even not shown, however balloon degeneration occurred. The necrosis was also less severe in rats given Cernitin T60 orally [group 3]. In 2 rats of this group necrosis disappeared almost completely.

Discussion

Various forms of treatment have been suggested for hepatic lesions: cysteine, glutathione, methionine, choline, vitamins, hormones and organ extracts. Although there are many drugs used in treatment of liver diseases, their effectiveness is very often insufficient and questioned. Search for new drugs and methods of pharmacotherapy of liver damage require therefore further perpetual attention.

Severe injury of liver cells has been evoked by CCl_4 in our study. Remarkable centrilobular necrosis and ballooning, as well as fatty infiltration of liver cells were observed. This was accompanied by marked and significant elevation of serum enzymes activity and bilirubin concentration. Such a model of liver damage [6] can be useful for evaluation of potentially protective and therapeutic agents. Such a strong destruction of liver cell would require a special and strong drug that could be able to remove completely all the alterations appearing in the form of histopathological and biochemical abnormalities. So potent and effective a drug has not existed, in our opinion, until now.

Our results can be assumed as promising. Cernitin T60 administered intraperitoneally and in less degree given orally possesses benefit effect on the liver of animals treated with CCl_4 . Serum glutamic pyruvic transaminase, accepted as a sensitive parameter in detecting structural abnormalities [2], and alkaline phosphatase activities were distinctly and significantly decreased in animals receiving Cernitin. Marked lowering of bilirubin level in the blood serum, as well as diminution of liver weight was also stated. These results were confirmed by the histopathological studies of the liver. Although triglycerides concentration per 1 g of liver homogenate was unchanged, nevertheless

it was decreased when calculated per total organ. Significance of our observations should be proved by using another models of liver cell damage, and in human beings suffering from

acute or chronic liver injury and its consequences.

Cernitin could be applied alone or in combination with other substances known as liver protecting agents.

Conclusion

Significance of Cernitin as liver protecting agent should be considered.

References

1. Bolinder A.: Unpublished data.
2. Cutler M.G.: Toxicol. Appl. Pharmacol. 1974, 28, 349.
3. Eggstein M., Kreutz F.H.: Klin. Wschr. 1966, 44, 262.
4. Gornall A.G., Bardanill C.J., David M.M.: J. Biol. Chem. 1949, 177, 751.

5. Krawczyński J., Okiński T.: Laboratoryjne Metody Diagnostyczne. PZWL, Warszawa 1967.
6. Marchand C., McLean S., Plaa G.L., Traiger G.: Biochem. Pharmacol. 1971, 20, 869.
7. Nielsen, N., Gömmer J., Lunden R.: Acta Chem. Scand. 1955, 9, 1100.
8. Nieslsen N.: Acta Chem. Scand. 1956, 10, 332.
9. Nilsson M.: Acta Chem. Scand. 1956, 10, 1.
10. Nilsson M., Phhaga R., von Sydow E.: Acta Chem. Scand. 1957, 11, 634.
11. Papacharalampous N.X.: Acta Hepato-Splen. 1964, 11, 27.
12. Reitman S., Fränkel S.: Am. J. Clin. Pathol. 1957, 28, 56.

Address of authors: Laboratory of Clinical
Pharmacology
Powstańców Wlkp.
72 70-111 Szczecin

Table 1. Serum glutamic pyruvic transaminase [SGPT] and serum alkaline phosphatase [SAP] activity in rats receiving Cernitin [50 mg/kg] T60 and GBX [mean±SE]

Group	Treatment	SGPT [units]	SAP [units/1]
1	–	38± 3	100± 4
2	CCl ₄	9900± 946	380± 28
3	CCl ₄ + T60 p.o.	6251± 429	286± 27
4	CCl ₄ + T60 i.p.	4775± 1036	230± 15
5	CCl ₄ + GBX p.o.	8214± 615	310± 21
6	CCl ₄ + GBX i.p.	10509± 340	252± 15
P	1/2	<0.001	<0.001
	2/3	<0.01	<0.05
	2/4	<0.01	<0.001
	2/5	>0.1	>0.2
	2/6	>0.5	<0.001

Table 2. Effect of Cernitin [50 mg/kg] T60 and GBX on serum bilirubin level [µmol/l] in rats receiving carbon tetrachloride

Group	Treatment	Mean ± SE
1	–	0.03± 0.001
2	CCl ₄	1.93± 0.21
3	CCl ₄ + T60 p.o.	1.13± 0.28
4	CCl ₄ + T60 i.p.	0.10± 0.02
5	CCl ₄ + GBX p.o.	0.38± 0.06
6	CCl ₄ + GBX i.p.	1.76± 0.31
P	1/2	<0.001
	2/3	<0.05
	2/4	<0.001
	2/5	<0.001
	2/6	>0.5

Table 3. Total protein level [g/100m³] in the blood of animals treated with Cernitin [50 mg/kg] T60 and GBX

Group	Treatment	Mean ± SE
1	–	6.7± 0.12
2	CCl ₄	6.6± 0.11
3	CCl ₄ + T60 p.o.	6.1± 1.67
4	CCl ₄ + T60 i.p.	6.1± 0.10
5	CCl ₄ + GBX p.o.	6.4± 0.10
6	CCl ₄ + GBX i.p.	6.0± 0.2
P	1/2	>0.5
	2/3	>0.5
	2/4	<0.001
	2/5	>0.3
	2/6	<0.01

Table 4. Triglycerides concentration in the liver homogenate [mmol/g] and liver weight calculated in g per 100 g body weight of animals receiving Cernitin [50 mg/kg] T60 and GBX [mean±SE]

Group	Treatment	Triglycerides	Liver Weight
1	–	0.20±0.02	2.83±0.06
2	CCl ₄	0.69±0.07	5.01±0.12
3	CCl ₄ + T60 p.o.	0.66±0.08	4.50±0.25
4	CCl ₄ + T60 i.p.	0.66±0.08	4.04±0.12
5	CCl ₄ + GBX p.o.	0.87±0.05	4.17±0.11
6	CCl ₄ + GBX i.p.	0.60±0.09	3.98±0.44
P	1/2	<0.001	<0.001
	2/3	>0.5	>0.5
	2/4	>0.5	<0.001
	2/5	<0.05	<0.001
	2/6	>0.4	<0.01

Table 5. Fatty infiltration of the liver cell examined histologically in rats receiving Cernitin [50 mg/kg] T60 and GBX

Group	Treatment	Rat nr									
		1	2	3	4	5	6	7	8	9	10
1	–	–	+	+	–	–	–	–	–	+	++
2	CCl ₄	++++	++++	++++	++++	++++	++++	++++	++++	++++	++++
3	CCl ₄ + T60 p.o.	++++	++++	+++	++++	+++	++++	++++	++	++	+++
4	CCl ₄ + T60 i.p.	++++	–	++++	++	++++	++++	++	++++	+++	++
5	CCl ₄ + GBX p.o.	++++	++	++++	–	++++	++++	++++	++++	++++	++++
6	CCl ₄ + GBX i.p.	++++	++++	+++	++++	++	++++	++++	++++	++++	++++

Infiltration was graded: – none
 + mild
 ++ moderate
 +++ marked
 ++++ Severe



Flower Pollen Extract and its Effect on the Liver

Effect of pollen extract (Cernitin™) on the course of poisoning with organic solvents

Ceglecka M

The aim of the study has been to experimentally estimate the chronic exposure of selected biochemical parameters of serum and microsomal level fraction in animals to a mixture of organic solvents. An attempt was made to alleviate the eventual changes by applying Cernitin™ preparation. The experiment was performed on male rats, Wistar strain. The rats were exposed to the organic solvents in a toxicological chamber with controlled parameters. Cernitin™ preparation was added to standard diet, being given to the animals in the form of balls. The biochemical investigations were carried out after a lapse of 3 and 6 month exposition. The range of the accomplished studies included: activity of enzymes (AspAT, AlAT, AP, ChE) bilirubin level and lipids content in blood serum. Lipids content was determined in liver homogenate. The content of protein, cholesterol, phospholipids and free fatty acids, was studied in liver microsomes. It has been shown that protracted exposure to the mixture of organic solvents elicits an increase in the activity of the studied aminotransferases and alkaline++ phosphatase, as well as a decrease in the activity of cholesterase. The changes in activity are accompanied by a rise in the content of lipids. Cernitin™ preparation used prophylactically normalizes impairments affecting the studied enzymatic and lipid parameters.

PMID: 1290355, UI: 93175719

Zakładu Toksykologii Instytutu Farmakologii, Toksykologii Pomorskiej Akademii Medycznej

Ann Acad Med Stetin 1992;38:79-95



Effect of Pollen Extracts (Cernitin™ preparation) on Selected Biochemical Parameters of Liver in the Course of Chronic Ammonium Fluoride Poisoning in Rats

Mysliwiec Z

The aim of the paper has been the experimental evaluation of protracted exposure to ammonium-fluoride vapors exerted on selected biochemical parameters in serum as well as microsomal fraction of the liver in animals. An attempt was made to ameliorate eventual changes by using Cernitin™ preparation. The experiment was performed on male rats of Wistar strain. The rats were exposed to NH₄F in a toxicological chamber with controlled parameters. Cernitin™ was added to standard diet and given to animals in the form of balls. The studies were carried out after 3 and 6 month-long exposure. The range of the performed studies covered: activity of enzymes (AspAT, AlAT, AP, ChE) and content of bilirubin as well as lipids were studied in the blood serum. Content of proteins, cholesterol and phospholipids was investigated in the liver homogenate. It has been shown that chronic exposure to NH₄F vapors causes a rise in the activity of studied aminotransferases and alkaline phosphatase, and a decreases in activity of cholinesterase. The changes in activity were accompanied by an increase in the content of lipids. Prophylactic application of Cernitin™ preparation normalizes the disorder involving the studied enzymatic and lipid parameters.

PMID: 8154624, UI: 94205741

Zakładu Toksykologii Instytutu Farmakologii i Toksykologii Pomorskiej Akademii Medycznej





Flower Pollen Extract and its Effect on the Liver

Experimental evaluation of the effect of pollen extract on the course of paracetamol poisoning

Juzwiak S

Studies were performed on 670 male mice of Swiss strain. Cernilton (mixture of preparation Cernitin™ T-60-100 mg/kg and Cernitin™ GBX--20 mg/kg emulsified by using Imwitor 370) was intraperitoneally administered in a volume of 30 ml/kg of body mass. LD50 of paracetamol was fixed after intraperitoneal administration. Cernilton was given 1 h before or 1 h after paracetamol in a dose LD100 and LD50, thereafter the survival time and the number of deceased animals were determined. The effect of Cernilton preparation on the lesion of the liver induced by paracetamol was studied in 5 groups with 10 mice each: group 1--control; group 2--paracetamol; group 3--Cernilton, after 1 h paracetamol; group 4--paracetamol; after 1 h Cernilton; group 5--Cernilton. Paracetamol was injected in the following manner: a--300 mg/kg in a single dose, estimation after 3 h, b--300 mg/kg in single dose--section after 24 h, c--230 mg/kg/24 h single dose--estimation after 24 h, d--230 mg/kg/24 h four times--section after 24 h, e--230 mg/kg/24 h--seven times--estimation after 24 h. The degree of hepatic lesion was evaluated on the basis of the activity of alanine and asparagine aminotransferase as well as alkaline phosphatase, total bilirubin concentration in serum, the content of reduced glutathione and cytochrome P-450 in the liver as well as histological and histochemical examinations (glycogen, lipids) of the liver. It has been disclosed that Cernilton increases the survival rate of animals and decreases the hepatic lesion in the course of acute paracetamol intoxication, Cernilton is the factor that effectively normalizes the biochemical and morphological indices of hepatic lesions having been caused by repeated use of toxic paracetamol dose. The therapeutic action of pollen extracts is more effective than prophylactic one. The role of glutathione is significant in the mechanism of protective activity of the pollen extract.

PMID: 8154623, UI: 94205740

Zakładu Farmakologii Instytutu Farmakologii i Toksykologii Pomorskiej Akademii Medycznej

Ann Acad Med Stetin 1993; 39:57-69





Flower Pollen Extract and its Effect on the Liver

Hepatoprotective effect of flower pollen lipid extract in paracetamol-induced hepatotoxicity in mice

Czarnecki R, Librowski T, Polanski M.

Katedra Farmakodynamiki Collegium Medicum UJ.

Hepatoprotective effects of the lipid flower pollen extract (LEPK) in paracetamol intoxication in mice were shown. Normalization of A1AT and LDH--biochemical indicators of necrotic changes in the hepatic cells, and high protection ultra structural cell organelle such as mitochondrion substantially testifies to the hepatoprotective effect of investigated lipid flower pollen extract on the hepatic cells.

PMID: 10481382 [PubMed - indexed for MEDLINE]
Folia Med Cracov. 1997;38(3-4):53-61.



Influence of Cernitin Extracts on Serum and Liver Lipids in Rats Fed on a High-Fat Diet

L. SAMOCHOWIEC, J. WÓJCICKI

Institute of Pharmacology and Toxicology, Medical Academy, Powstańców Wlkp. 72, 70-111 Szczecin, Poland

Two products are obtained by AB Cernelle from the pollens: Cernitin T60 and Cernitin GBX. Cernitin T60 contains mainly water soluble and Cernitin GBX mainly fat soluble substances. There are present many important, from the biological point of view components such, as amino acids, vitamins, enzymes, coenzymes, sterols, minerals and trace elements [8, 9, 10, 11].

Cernitin reveals anti-inflammatory properties [5]. It is an effective substance for the therapy of prostatic and urethral conditions [1, 12, 14]. Considering the chemical composition of pollen, the influence of Cernitin on the metabolic processes can be supposed.

The purpose of the investigation was to study the effectiveness of Cernitin in the experimentally induced hyperlipidemia.

Material and Methods

Cernitin was kindly supplied by AB Cernelle (Vegeholm, Sweden). The study included 72 male Wistar rats on a standard laboratory diet with body weight ranging from 160 g to 200 g at the beginning of the investigation. The animals were divided into 6 equal groups: Group 1—controls, Group 2—received a high-fat diet (HFD), Group 3—rats were given HFD and Cernitin T60 175 mg/kg/day, Group 4—animals were fed on a HFD and Cernitin T60 50 mg/kg/day. Group 5—rats were administered HFD and received simultaneously Cernitin GBX 10 mg/kg/day. Group 6—was given HFD and Cernitin GBX 50 mg/kg/day.

The HFD consisted of hydrogenated coconut oil 6.0 g/kg/day, cholesterol 3.0 g/kg/day and cholic acid 0.2 g/kg/day. Cernitin substances were given orally. Experiment covered a period of 24 weeks.

The animals were fasted for 16 hrs prior to dissection. After a mild ether anesthesia the

thorax of the animals was opened and blood was drawn from the ascending aorta. At the same time the liver was removed; it was washed immediately in ice-cold isotonic solution and homogenated.

In the blood serum and liver homogenate study on lipids was carried out. The level of total lipids was determined according to Postma and Stroes [13], triglycerides according to Eggstein and Kreutz [4], total cholesterol according to Blaszczyzyn [2], free fatty acids according to Duncombe [3], β -lipoproteins according to Kellen and Belaj [6] and lipid phosphorus according to King and Wootton [7]. Total lipids, triglycerides and total cholesterol were detected in liver homogenate by the same methods. The electrophoretic separation of lipoproteins was carried out on agarose. Glucose concentration in the blood serum was tested with the orthotoluidine method. The results were elaborated statistically using the Student's t-test.

Results

Table 1 and Table 2 show the effect of Cernitin on the serum lipid levels of rats fed on the HFD. Except for lipid phosphorus, all lipid fractions were elevated significantly in the HFD-treated rats: total lipids were increased by 19%, triglycerides by 39%, total cholesterol showed a rise by 53%, free fatty acids by 34% and β -lipoproteins by 106%. Therapy of HFD-treated animals with Cernitin T60 resulted in a reduction of serum lipids. The concentrations of the lipids do not drop to the normal levels of the controls.

In rats receiving HFD (group 2) α -Lipoproteins level was markedly decreased with simultaneous elevation of pre- β and β -lipoproteines (Table 3). A-Lipoproteins level was increased in animals receiving Cernitin T60, as compared with group 2.

Table 1. Effect on Cernitin on mean (\pm SD) serum total lipids, triglycerides and total cholesterol level in rats fed on a high-fat diet (HFD)

Group	Treatment	Total Lipids g/l	Triglycerides (mmol/l)	Total cholesterol (mmol/l)
1	–	2.19 \pm 0.15	1.15 \pm 0.10	1.31 \pm 0.24
2	HFD	2.61 \pm 0.38	1.60 \pm 0.20	2.01 \pm 0.35
3	HFD + Cernitin T60 175 mg/kg	2.35 \pm 0.38	1.46 \pm 0.30	1.49 \pm 0.47
4	HFD + Cernitin T60 50 mg/kg	2.56 \pm 0.41	1.32 \pm 0.14	2.32 \pm 0.33
5	HFD + Cernitin GBX 10 mg/kg	2.80 \pm 0.42	1.66 \pm 0.18	1.99 \pm 0.40
6	HFD + Cernitin GBX 50 mg/kg	2.46 \pm 0.71	1.39 \pm 0.27	2.11 \pm 0.22
	P 1/2	<0.01	<0.001	<0.001
	P 2/3	>0.1	>0.2	<0.01
	P 2/4	>0.7	<0.001	<0.05
	P 2/5	>0.2	>0.4	>0.8
	P 2/6	>0.5	>0.05	>0.4
	P 3/4	>0.2	>0.2	<0.001
	P 5/6	>0.1	<0.02	>0.3

Table 2. Effect of Cernitin on mean (\pm SD) serum level of free fatty acids, β -lipoproteins and lipid phosphorus level in rats fed on a high-fat diet (HFD)

Group	Treatment	Free fatty acids (μ mol/l)	β -Lipoproteins (g/l)	Lipid phosphorus (mmol/l)
1	–	440 \pm 120	0.30 \pm 0.04	0.061 \pm 0.005
2	HFD	590 \pm 130	0.62 \pm 0.15	0.066 \pm 0.009
3	HFD + Cernitin T60 175 mg/kg	480 \pm 150	0.51 \pm 0.08	0.061 \pm 0.013
4	HFD + Cernitin T60 50 mg/kg	570 \pm 160	0.51 \pm 0.06	0.068 \pm 0.008
5	HFD + Cernitin GBX 10 mg/kg	600 \pm 100	0.68 \pm 0.15	0.068 \pm 0.008
6	HFD + Cernitin GBX 50 mg/kg	520 \pm 120	0.57 \pm 0.09	0.072 \pm 0.013
	P 1/2	<0.01	<0.001	>0.05
	P 2/3	<0.05	<0.05	>0.2
	P 2/4	>0.6	<0.05	>0.6
	P 2/5	>0.7	>0.2	>0.3
	P 2/6	>0.1	>0.3	>0.1
	P 3/4	>0.1	>0.8	>0.8
	P 5/6	>0.05	<0.05	>0.5

Table 3. Electrophoretic separation of lipoproteins into fraction (mean \pm SD)

Group	Treatment	A-Lipoproteins	Pre- β -Lipoproteins	B-Lipoproteins
1	–	69.03 \pm 7.35	19.19 \pm 5.16	11.78 \pm 3.90
2	HFD	40.81 \pm 14.77	34.87 \pm 10.59	24.32 \pm 8.14
3	HFD + Cernitin T60 175 mg/kg	46.64 \pm 6.90	40.22 \pm 7.79	13.14 \pm 3.52
4	HFD + Cernitin T60 50 mg/kg	59.57 \pm 9.50	20.86 \pm 4.71	19.65 \pm 7.32
5	HFD + Cernitin GBX 10 mg/kg	38.86 \pm 6.73	45.06 \pm 6.51	18.07 \pm 2.74
6	HFD + Cernitin GBX 50 mg/kg	41.41 \pm 7.73	38.51 \pm 7.02	20.08 \pm 3.61

Table 4. Lipids concentration (mean±SD) in the liver homogenate (calculated per 1 g of the tissue)

Group	Treatment	Total lipids (mg)	Triglycerides (mmol)	Total cholesterol (mmol)
1	–	0.34±0.03	0.21±0.03	0.09±0.02
2	HFD	0.69±0.06	0.43±0.06	0.22±0.06
3	HFD + Cernitin T60 175 mg/kg	0.57±0.11	0.43±0.11	0.28±0.08
4	HFD + Cernitin T60 50 mg/kg	0.51±0.08	0.38±0.08	0.20±0.04
5	HFD + Cernitin GBX 10 mg/kg	0.60±0.09	0.37±0.06	0.20±0.03
6	HFD + Cernitin GBX 50 mg/kg	0.60±0.07	0.36±0.06	0.24±0.05
	P 1/2	<0.001	<0.001	<0.001
	P 2/3	<0.01	>0.9	<0.05
	P 2/4	<0.001	>0.1	>0.3
	P 2/5	<0.01	<0.02	>0.4
	P 2/6	<0.01	<0.01	>0.3
	P 3/4	>0.1	>0.2	<0.02
	P 5/6	>0.8	>0.5	>0.05

All lipid fractions examined in the liver homogenate were significantly elevated under the influence of HFD: total lipids by 103%, triglycerides by 105% and total cholesterol by 144% (Table 4). Administration of Cernitin products did not affect the lipids in homogenate, in comparison with animals of group 2.

The glucose blood level in rats fed on a HFD was higher by 34%. It was significantly diminished in animals treated with Cernitin T60 in a dose 175 mg/kg (Table 5).

The liver weight was found to be increased in those animals, that were administered HFD alone. The weight of this organ was decreased in group receiving Cernitin T60 (Table 6).

The body weight of all groups of animals was being elevated in the course of experiment (Table 7). Rats of group 4, group 5, and group 6 shows the highest increase in the body weight

Table 5. Glucose level (mean±SD) in the blood serum of rats receiving Cernitin

Group	Treatment	Glucose (mmol/l)
1	–	4.40±0.64
2	HFD	6.92±0.92
3	HFD + Cernitin T60 175 mg/kg	5.83±1.05
4	HFD + Cernitin T60 50 mg/kg	7.25±1.00
5	HFD + Cernitin GBX 10 mg/kg	6.57±0.64
6	HFD + Cernitin GBX 50 mg/kg	6.44±1.09
	P 1/2	<0.001
	P 2/3	<0.01
	P 2/4	>0.3
	P 2/5	>0.2
	P 2/6	>0.2
	P 3/4	<0.001
	P 5/6	>0.6

Table 6. Liver weight of rats (mean±SD) receiving Cernitin

Group	Treatment	Liver Weight (g/100 g body weight)
1	–	2.64±0.17
2	HFD	3.06±0.22
3	HFD + Cernitin T60 175 mg/kg	2.80±0.41
4	HFD + Cernitin T60 50 mg/kg	2.84±0.21
5	HFD + Cernitin GBX 10 mg/kg	3.05±0.20
6	HFD + Cernitin GBX 50 mg/kg	3.19±0.23
	P 1/2	<0.001
	P 2/3	>0.05
	P 2/4	<0.01
	P 2/5	>0.9
	P 2/6	>0.1
	P 3/4	>0.7
	P 5/6	>0.1

Table 7. Mean body weight of rats in the course of experiment expressed n percentage (initial body weight was taken as 100%)

Group	Weeks											
	2	4	6	8	10	12	14	16	18	20	22	24
1	115	124	120	129	129	144	145	148	153	158	160	166
2	104	94	122	132	137	145	143	150	149	158	159	167
3	94	110	119	129	137	142	147	150	154	162	164	164
4	114	129	145	152	156	167	168	178	173	180	183	194
5	109	125	139	149	153	161	166	173	172	181	184	188
6	108	124	133	139	152	160	159	170	167	177	180	186

Discussion and Conclusion

Our studies showed that Cernitin – the microbiologically prepared extract from the pollens of specially selected plant, reduced the disturbances in lipid metabolism caused by a HFD. Among the examined products, Cernitin T60 was active substance regarding affecting the metabolism. These results are to some degree in agreement with our previous investigations concerning the evaluation of effectiveness of bee-pollen as a raw material in experimental hyperlipidemia [15]. However Cernitin products seem to be less active, at least in the doses applied. Therefore it would be advisable to check the metabolic activity of the Cernitin products administered in various doses separately and in combination, both orally and intraperitoneally.

Another observation [15] confirmed in this study is an increase of body weight of animals treated with Cernitin. Significance of that fact may be considered in animals as well as in human

beings. Our studies showed that Cernitin is able to improve lipid metabolism disturbances in animals.

References

1. Ask-Upmark E.: Acta Med. Scand. 1967, 181, 355.
2. Blaszczyzyn M.: Wiad. Lek. 1970, 23, 1413.
3. Duncombe W. C.: Clin. Chim. Acta 1964, 9, 121.
4. Eggstein M., Kreutz F. M.: Klin. Wschr. 1963, 41, 200.
5. Itah R.: J. Med. Soc. Toho Univ. 1968, 16, 1.
6. Kellen J., Belaj J.: Klin. Wschr. 1963, 41, 200.
7. King E. J., Wootton I. D. P.: Microanalysis in Medical Biochemistry. Churchill Ltd., London 1956.
8. Kvanta E.: Acta Chem. Scand. 1968, 22, 2161.
9. Lunden R.: Grana Palynolog. 1956, 1, 3.
10. Nielsen N., Holmström B.: Acta Chem. Scand. 1957, 11, 101.
11. Nielsen N., Grommer J., Lunden R.: Acta Chem. Scand. 1955, 9, 1100.
12. Ohkoshi M., Kawamura N., Nagakubo I.: Jap J. Clin. Urol. 1967, 21, 73.
13. Postma T., Stroes J. A. P.: Clin. Chim. Acta 1966, 22, 509.
14. Saito Y.: Clin. Exp. Med. 1967, 44, 2.
15. Samochowiec L., Wójcicki J.: Herba Polon. 1981, 27, 333.



Flower Pollen Extract and its Effect on the Liver

The Effect of Cernitins on Galactosamine-Induced Hepatic Injury in Rat

JERZY WOJCICKI, LEONIDAS SAMOCHOWIEC and ALEKSANDER HINEK

Institute of Pharmacology and Toxicology, and Department of Histology and Embryology, Medical Academy, Powstancow Wilk. 72, 70-111 Szczecin

Cernitins correspond to microbiologically fermented pollen extract. Cernitin T60 contains mainly water soluble, while Cernitin GBX mainly fat-soluble substances. The aim of the present work was to examine the effect of Cernitins on the d-galactosamine-induced liver damage in rat. It has been shown, that galactosamine administration to rat resembles viral hepatitis both biochemically and histologically. Our studies proved that Cernitin T60 given orally or intraperitoneally inhibited or counteracted the elevation of amino transferases activity and the inflammatory process, necrosis and steatosis of the liver cells. The protective effect of Cernitin GBX on the liver parenchyma was only slightly expressed. It is concluded; that application of pollen extracts in-patients with liver diseases should be considered.

Cernitins are obtained from the pollen raw materials (AB Cernelle, Vegeholm Sweden). Cernitin T60 contains mainly water soluble, while Cernitin GBX mainly fat-soluble substances. The chemical composition of pollen has been subjected to several investigations. Numerous chemical substances have been identified and isolated from pollen: 21 amino acid (including 10 essential amino acids), all known vitamins, enzymes, coenzymes, steroids, minerals, and trace elements, as well as streptolysin inhibitory factor.

Previously we have demonstrated the protective effect of linden pollen and Cernitins against fatty infiltration, carbon tetrachloride, and ethionine-induced liver damage. However, hepatic impairment as the result of carbon tetrachloride and ethionine poisoning in laboratory animals does not necessarily represent an adequate experimental model of liver disease in humans. So, we decided to examine the effect of Cernitins in the galactosamine model in rats. Galactosamine administration induces an inflammatory response in the liver that in some aspects resembles the reaction seen clinically in viral hepatitis.

Materials and Methods

Ten groups of ten Wistar male rats weighing 190-250 g were used. Animals of group 1 served as the controls. Rats of group 2 received galactosamine. The remaining groups were treated with Cernitins for five days and challenged with galactosamine; four groups were given Cernitin T60: 50mg/kg per day (p.d.), orally (p.o) by intubation (group 3), 200mg/kg p.d., p.o. (group 6). The further four groups received Cernitin GBX: 50mg/kg p.d., p.o. (group 7), 200 mg/kg p.d. / p.o. (group 8), 50 mg/kg p.d., i.p. (group 9) and 200mg/kg p.d., i.p. (group 10). The animals were challenged with d-galactosamine hydrochloride on the third day at the dose of 400 mg/kg i.p. three times within 24 h. They were fasted for 16 h prior to autopsy.

D-galactosamine hydrochloride was purchased from E. Merck (Darmstadt) and Cernitins were kindly delivered by AB Cernelle (Vegeholm, Sweden).

After a mild ether anesthesia, the thorax of the animals was opened and blood was drawn from the ascending aorta. In the blood serum the following biochemical parameters were determined: alanine aminotransferase (A1AT) and aspartate aminotransferase (AspAT) activity according to Reitman and Frankel, alkaline phosphatase activity according to the method of Bodansky and bilirubin level by the method of Malloy and Evelyn. The results were analyzed by Duncan's test.

Specimens for histopathological studies were always taken from the same place of the liver. For routine microscopic investigations they were stained with hematoxylin and eosin (HE), for the lipids presence with Sudan black and for collagen fibers with Van Gieson's mixture.

Results

D-Galactosamine treatment of rats resulted in a marked increase of enzymes activity and bilirubin concentration in the blood serum of animals (Table 1). When compared to the control group, the challenging dose of galactosamine resulted in a 47-fold increase in A1AT activity and 17-fold increase in AspAT activity; alkaline phosphatase activity was elevated by 600% in these animals. Cernitin T60 application was associated with a significant and marked drop of A1AT, AspAT, and

alkaline phosphatase activity as well as the bilirubin concentration in the blood serum as compared with group 2. In rats of group 3, i.e. receiving Cernitin T60 50mg/kg orally, AspAT and alkaline phosphatase activity and bilirubin level remained normal, while A1AT activity appeared to be close to the value established for the control group. Cernitin GBX treatment of rats injected with galactosamine caused distinctly smaller decrease of the examined biochemical parameters than in Cernitin T670 treated animals. Amino-transferases activity was markedly lower after intraperitoneal application of Cernitin GBX, as compared with oral dosing. Oral administration of Cernitin GBX 200mg/kg (group 8) did not produce significant changes in A1AT and alkaline phosphatase activity as well as in bilirubin concentration, in comparison with animals receiving galactosamine alone (group 2).

Table 1. Serum alanine aminotransferase (A1AT), aspartate aminotransferase (AspAT), alkaline phosphatase (AP) activity and total bilirubin (B0 level in rats receiving Cernitin T60, Cernitin GBX and treated with galactosamine (G). Mean \pm SE. P.o= orally, i.p. = intraperitoneally

Extensive morphological alterations resembling viral hepatitis were observed in liver sections taken from rats challenged with galactosamine (Fig. 1). Numerous and huge cellular infiltrations comprised mononuclear cells, mainly lymphocytes, and mononuclear phagocytes as well as few granulocytes, accompanied by massive parenchymal cell lysis and vacuolar degeneration, visible in portal spaces and in marginal zones of the lobules (Fig. 2). Cellular infiltrations in sinusoidal vessels surrounded the damaged parenchymal liver cells. Furthermore, fine size droplet fatty degeneration appearing in the peripheral, intermediary and central zones of the lobule was also observed (Fig. 3). A slight increase in fibrous connective tissue existed and there were islands of acute necrosis throughout the section. Protective effect of Cernitin T60 against galactosamine-induced hepatic alterations was evident (Fig. 4). There were no signs of fatty degeneration and necrosis. Cellular infiltrations were almost not visible, slight dilatation of sinusoids as well as moderate hyperemia occurred (fig. 5). Only single mononuclear leukocytes of varying size could be seen in the portal space (Fig. 6). Liver of rats treated with galactosamine did not show quite evident protective action of orally administered Cernitin GBX on the parenchymal liver cells.

Extensive leukocyte infiltration was visible (Fig. 7) and fatty degeneration of the liver cell appeared (Fig. 8). However, in rats receiving Cernitin GBX intraperitoneally a slight positive effect could be observed: cellular infiltration necrosis and fatty degeneration of the liver cell was decreased as compared with animals receiving galactosamine alone. Summary of histopathological studies is presented in Table 2.

Fig. 1. Light microscopic appearance of rat liver treated with galactosamine resembling damage evoked by viral hepatitis. Stain: HE. Magn. X 130

Fig. 2. Liver of a rat treated with galactosamine. Huge leukocyte infiltration of portal space accompanied by massive parenchymal cell lysis and vacuolar degeneration in marginal zones is clearly visible. Stain: HE. Magn. X 270.

Fig. 3. The multiple fine size droplet degeneration of parenchymal liver cells of a rat treated with galactosamine. Stain: Sudan black. Magn. X 270

Fig. 4. Liver from a rat treated with Cernitin T60, 50 mg/kg orally and challenged with galactosamine. The picture demonstrates the beneficial effect of Cernitin T60 on galactosamine-induced hepatic injury. No signs of leukocyte infiltration, no such a heavy damage of hepatocytes as in the liver of a rat receiving galactosamine alone can be seen. Stain HE. Magn. x 130

Fig. 5. Liver from a rat, which was administered Cernitin T60 200 mg/kg orally. There are no signs of significant injury of the liver cells. Dilatation of sinusoids and hyperemia occurs. Stain: HE. Magn. x 550

Fig. 6. Grouping of single mononuclear leukocytes of varying size in the portal space of liver from a rat poisoned with galactosamine and protected with Cernitin T60 (50 mg/kg i.p.). The hepatocytes do not demonstrate clear signs of degeneration. Stain: HE. Magn. x 550

Fig. 7. Liver from a rat treated with galactosamine does not show the protective action of Cernitin GBX applied orally 200mg/kg. Massive leukocyte infiltration of marginal zones of the lobules followed by degeneration or lysis of parenchymal cells is visible. Stain: HE. Magn. x 270

Fig. 8. Numerous Sudan-positive granules in the liver of a rat given Cernitin GBX (200 mg/kg orally) and galactosamine. The range of lipid degeneration is almost the same as after administration of galactosamine alone. Stain: Sudan black. Magn. x 270

Table 2. Summary of histopathological abnormalities

Discussion

The liver can be damaged and its functional properties affected in a multiple ways. The damage may be caused by the direct action of toxic substances or may result from secondary reactions. Direct action is associated with d-galactosamine. It has been shown, that the degree of severity of galactosamine-induced hepatitis is dependent on the species of animals used. Galactosamine administration to rats resembles viral hepatitis both biochemically and histologically.

Exposure of rats to three intraperitoneal doses of galactosamine, three times within 24h, caused acute hepatitis with increase of AspAT and A1AT activities and intensive histopathological abnormalities of the liver including cellular infiltration, necrosis, fatty degeneration and fibrosis. Amino-transferases, especially A1AT represent highly specific index of hepatocellular injury and are much more sensitive to minimal or moderate damage of the liver than the other hepatic function tests. The amino-transaminases activity in blood serum is parallel to the degree of liver cell injury. This was confirmed by our investigations, also in respect to prevention of the occurrence of hepatic damage. Elevation of the A1AT activity indicates, that one of the first hepatic responses to galactosamine poisoning comes from parenchymal cells and involves the activity of one or more enzymes. Galactosamine toxicity causes the appearance of specific lesions in the liver cells, one characterized by inhibition of nuclear RNA synthesis accompanied by nuclear fragmentation, the other by inhibition of protein synthesis followed by accumulation of aggregates between the stacks of rough endoplasmic reticulum. Since the administration of uridine prevents and reverses in vivo inhibition of both synthesis but not the accumulation of aggregates, it is likely that an acute deficiency of uridine triphosphate due to accumulation of stable uridine diphosphate-galactosamine is the intrinsic mechanism of toxicity.

Our studies proved that Cernitins, corresponding to microbiologically fermented pollen extracts, protected against liver injury caused by d-galactosamine. Cernitin T60 administered both orally and intraperitoneally brought about a rapid, significant reversion to normal or almost normal amino-transferases and alkaline phosphatase activity as well as elevated bilirubin level. Also the damage observed histologically disappeared in animals receiving Cernitin T60 that inhibited or counteracted the inflammatory process, necrosis and steatosis of the liver cell. The protective effect of Cernitin GBX on the liver parenchyma was only slightly expressed. Inhibition of ethionine-induced rat liver injury by pollen extracts was demonstrated by us previously. In rats treated with ethionine and receiving Cernitins we noticed the increased number of nucleoli, attributed probably to the accelerated synthesis of nuclear RNA. Thus, the positive effect of Cernitins may be in consequence due to the potentiated synthesis of proteins exhibiting protective properties against the liver cell injury.

On the other hand, the definite anti-inflammatory action of Cernitin extracts was revealed in the case of croton oil-induced oedema. In the cotton pellet test in rats Cernitin T60 showed an anti-inflammatory activity corresponding to the inflammation-inhibiting effect of phenylbutazone, but was completely devoid of toxicity. It was also possible to confirm the anti-inflammatory action when compared with very active intraperitoneally injected anti-inflammatory agents. It has been proved that the action of pollen extracts is not due to the liberation of corticosteroids.

It is undeniable that Cernitin T60 prevents not only necrosis, but also lipid accumulation. Cernitin T60 has clearly visible lipotropic effect. The mechanism of this action is unknown. It can be attributed to the supply of SH groups which come from methionine and cystine contained in pollen. However, our conclusions favor the polyfactorial basis of the effect of Cernitin T60 on the galactosamine induced liver injury.

Finally, the results of our investigation suggest the possibility of pollen extracts application in patients suffering from acute and chronic liver disease; especially that Cernitins are practically un toxic and show excellent tolerance properties.

References

1. DESSI P.: *Cernilton. Pharmacological and toxicological tests.* Unpublished data.
2. FREGNAN G.B., CHIELI T. and PRADA M.: *The protective effect of dihydroxy- dibutyl- ether against acute drug-induced intoxication in rodents.* Acta Terap., 1982, 8, 189-199.
3. GLOMME J. and RASMUSSEN E.W.: *Studies on the effect of Cernitin (pollen extract) in the diet using animal material.* Unpublished data.
4. ITOH R.: *Pharmacological studies of Cernilton, Cernitin GBX and Cernitin T60.* J. Med. Soc. Toho Univ., 1968, 15, 1-11.
5. JAMES G.W.L. PICKERING R.W. and PARKER F.L.: *An investigation of hepatotoxicity of d-galactosamine in different species of animal.* Arzneimittel.- Forsch., 1975, 25, 1593-1594.
6. KEPPLER D.O. R., RUDIGIER J. F. M., BISCHOFF E. and DECKER Z.F.A.: *The trapping of uridine phosphates by d-galactosamine, d-glucosamine and 2-deoxy-d-galactose. A study on the mechanism of galactosamine hepatitis.* Eur.J. Biochem., 1970, 17, 246-251.
7. KRAWCZYNSKI J. *Laboratoryjne Metody Diagnostyczne.* PZWL, Warszawa 1967.
8. KVANTA E.: *Streptolysin inhibitory factor in pollen.* Acta Chem. Scand., 1970, 24, 1672-1680.
9. KVANTA E.: *Sterols in pollen.* Acta Chem. Scand., 1968, 22, 1261-1265.
10. NIELSON N., GROMMER J. and LUDEN R.: *Investigations on the chemical composition of pollen from some plants.* Acta Chem. Scand., 1957, 9, 1672-1680.
11. NIELSON N. and HOLMSTROM B.: *On the occurrence of folic acid, folic acid conjugates and folic acid conjugases in pollen.* Acta Chem. Scand., 1957, 11, 101-104.
12. PICKERING R. W., JAMES G. W. L. and PARKER F.L.: *An investigation of some parameters, that affect the galactosamine model of hepatitis in the rat.* Arzneimittel- Forsch., 1975, 23, 1591-1592.
13. REITMAN S. and FRANKEL S.: *A colorimetric method for determination of serum glutamic oxalacetic and glutamic pyruvic transaminases.* Amer. J. Clin. Path., 1957, 28, 56-62.
14. SAMOCHOWIEC L. and WOJCICKI J.: *Effect of pollen on serum and liver lipids in rats fed on a high-lipid diet.* Herba Polon., 1981, 27, 333-339.
15. SHINOZUKA H., FARBER J.L., KONISHI Y. and ANUKARAHANONIS T.: *D-galactosamine and acute liver cell injury.* Fed. Proc., 1973, 32, 1516-1517.
16. WOJCICKI J. and SAMOCHOWIEC L.: *Inhibition of ethionine-induced rat liver injury by Cernitins.* Herba Polon., in press.
17. WOJCICKI J. and SAMOCHOWIEC L.: *Effect of Cernitins on the hepatotoxicity of carbon tetrachloride (CCl₄) in rats.* Herba Polon., in press.

Received in July 1984



Findings on impairment of hepatic function through the "Pollen Extract G63" of Graminex Company

Hiromi Yokoyama Naofumi Suzuki Yoshimi Nishimura
(Kanda New Medical Clinic)

Pollen Extract, containing a rich source of nutrition (amino acids, minerals, and vitamins), represents the birth of the next generation of plant substances that should not be overlooked and is a substance with not yet known hidden effects. ED or andropause are modern-day diseases concomitant with impairment of liver function among male patients. Excessive alcohol consumption, nervous stress, and high calorie diets are mostly cited as the causes of a recurring vicious cycle. Protein, vitamins, and minerals are necessary for sufficient repair of hepatocytes (liver cells). In our report this time the effect of all that is contained in pollen extract was studied in terms of liver function impairment.

Objective and Method

At the Clinic, 5 patients which indicated for impairment of hepatic function were administered dosages of Pollen extract G63 over a period from 3 months to 5 months. The hepatic function was examined before administration started and after administration stopped (1 month~5 months afterward) and a determination made of the effect.

The pollen extract G63 used in the trial was produced by Graminex Company in Ohio, USA from the pollen of raw materials such as rye, corn, and timothy hay (referred to as Phlegm pratense in Japan) which were cultivated without using agrochemicals or genetically modified

varieties. (However, a slight amount of pollen as weeds from timothy (referred to as Phleum pratense in Japan) was also included.)

The pollen which has a double hull is not digested or absorbed even when ingested since it has strong resistance to acid and heat (cannot be destroyed even at 300 deg C). Graminex Company using a special technology is able to separately extract G60 (water soluble nutrition component) and GFX (lipid soluble component) and we received the product G63 which is a 20:1 combination G60 and GFX. The dosage was 6 tablets per day; three tablets each after breakfast and dinner. One 250 mg tablet contains 62.5 mg of pollen extract. (The daily quantity 375mg as pollen extract)

Results

Name	Gender	Age	Adm. Period	GOT	GPT	y-GTP	T-cho	TG
N.Y.	M	48	Before	67	186	119	244	197
			After 1 month	48	125	84	235	160
			After 2 months	31	60	76	239	174
			After 3 months	27	49	74	238	270
			After 5 months	35	65	76		
S.M.	M	71	Before	61	56	144	183	126
			After 2 months	73	65	198	195	114
			After 3 months	48	47	164		
			After 5 months	46	49	135		
K.M.	M	77	Before	47	47			
			After 2 months	26	29	152		
			After 3 months	26	29	178	136	161

Results

Among the 5 subjects all 5 experienced an improvement in GOT and GPT. However, the symptoms of medical case □ became worse after three months, although it can be considered that the reason for this was that alcohol consumption increased by the patient in response to the improvement achieved after one month. Medical case □ had hepatitis B, but improved dramatically from the first administration of pollen extract.

Discussion

Pollen extract is a substance that contains amino acids, and micro quantities of metal

4/19/2006

atoms (minerals) which have an antioxidant effect. It can be considered that blood flow is improved, fatigue is relieved, and the damage of the impaired hepatocytes is stopped and repaired at the smallest level.

Safety

Among the findings during the study, in particular there was no subject for which administration had to be stopped because of complaints of worsening condition. However, it is necessary to be cautious in the quantity of alcohol consumed as 2 individual complained that they did not drink to excess even though they drank alcohol.

